Case Report

First report of perforation of ligamentum flavum by sequestrated lumbar intervertebral disc

ABSTRACT

Disc fragments are well known to migrate to superior, inferior, or lateral sites in the anterior epidural space, posterior epidural migrated lumbar disc fragments is an extremely rare disorder, 61 cases have been reported to date. However, there were no cases with perforated ligamentum flavum (LF). We report a different case with perforation of ligamentum ligamentum by disc fragment. To the best of our knowledge, this is the first report of perforation LF by a posterior epidural migrated sequester disc.

Key words: Epidural; ligamentum flavum; lumbar intervertebral disc; posterior.

Introduction

Degenerative disc disease is one of the most common diseases of the spine. [1-3] Sciatica or lumbosacral radiculopathy is usually caused by disc herniation. [4] For decades, lumbar discectomy has been one of the most common surgical practices performed by neurosurgeons. [5,6] A "typical" disc herniation protrudes mediolaterally into the spinal canal, the migration of the lumbar intervertebral disc fragment to the posterior epidural space is a rare event. [7] Lombardi first described this condition in 1973. [8] At present, neurosurgical practice is confronted by an explosion of technology. [9-11]

Rapid advances in neurosurgical knowledge and technology are putting increased pressure on neurosurgeons to process huge quantities of information, with requirements for continuous learning and updating scientific knowledge and skills which are time-consuming but essential, [12] and significant advances occurred in investigative methods such as magnetic resonance imaging and computerized tomography (CT) heralded a revolution in noninvasive imaging of the spinal disorder, this revolution leaded to increase the preoperative diagnosis of posterior epidural migrated lumbar disc, and 61 cases have been reported to date. [7] We report the case of a 46-year-old woman presented with perforation of

her ligamentum flavum (LF) by sequestrated posterior epidural lumbar intervertebral disc. To the best of our knowledge, there are no previously reported cases of perforation LF by a posterior epidural migrated sequester disc.

Patient and Observation

A 46-year-old woman presented with left side radiculopathy started 2 weeks before admission. Clinical examination revealed steppage gait and a strength score of three-fifth on dorsiflexion of feet. Patellar reflex was depressed, and there were no sphincter dysfunction or no saddle anesthesia. History revealed no history of trauma neither

BULENT OZDEMIR, AYHAN KANAT, OSMAN ERSEGUN BATCIK, CIHANGIR ERTURK, FATMA BEYAZAL CELIKER¹, ALI RIZA GUVERCIN², UGUR YAZAR²

Departments of Neurosurgery and ¹Radiology, Medical Faculty, Recep Tayyip Erdogan University, Rize, ²Department of Neurosurgery, School of Medicine, Karadeniz Technical University, Trabzon, Turkey

Address for correspondence: Dr. Ayhan Kanat, Department of Neurosurgery, Medical Faculty, Recep Tayyip Erdogan University, 53100 Merkez Rize, Turkey. E-mail: ayhankanat@yahoo.com

This is an open access article distributed under the terms of the Creative Commons Attribution-NonCommercial-ShareAlike 3.0 License, which allows others to remix, tweak, and build upon the work non-commercially, as long as the author is credited and the new creations are licensed under the identical terms.

For reprints contact: reprints@medknow.com

How to cite this article: Ozdemir B, Kanat A, Batcik OE, Erturk C, Celiker FB, Guvercin AR, *et al.* First report of perforation of ligamentum flavum by sequestrated lumbar intervertebral disc. J Craniovert Jun Spine 2017;8:70-3.



Ozdemir, et al.: Perforation of ligamentum flavum by disc

fever nor weight loss. Laboratory test such as hemogram, sedimentation, and tumors markers was also normal. Magnetic resonance imaging showed a sequestrated disc fragment in the posterior epidural space of the left L4–L5 level that compressed the dural sac [Figures 1 and 2]. The patient underwent surgery using posterior approach. No urinary incontinence was noted. Laboratory tests revealed no abnormal findings.

Operative approach

The patient underwent surgery using posterior approach before performing left L4 hemipartial laminectomy, perforation of LF by posterior epidural migrated lumbar disc was noted [Figure 3]. When the sequestered fragment was followed downward, it was clearly seen that the disc fragment was posteriorly and laterally compressing the L5 root from the axilla. The extruded disk fragment was gently removed without incising LF and L4–L5 interspace was explored. Histopathology confirmed the disc. Postoperative course was uneventful. Figure 4 shows postoperative CT scan of the patient.

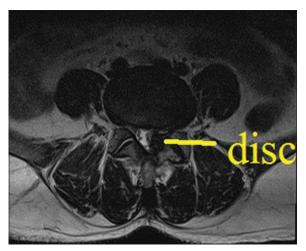

Figure 1: Axial magnetic resonance imaging sequestrated posterior epidural lumbar disc

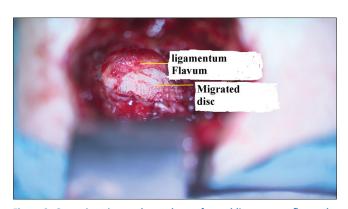

Figure 3: Operative picture shows the perforated ligamentum flavum by sequestrated posterior lumbar disc fragment

Discussion

In general, low back pain is one of the most common problems.^[13-17] One of its causes is lumbar disc which may migrate superiorly, inferiorly, or laterally. Posterior migration of sequestered disc fragment is very uncommon,^[7] but we first time report the perforation of LF by such a disc fragment. Our case should not be surprised because the intervertebral disc is the larger of two types of weight-bearing joints that make up the repeating vertebral motion segments in the spine.^[18] Having broad knowledge of anatomy is essential for practicing neurosurgery. Certain anatomical structures call for detailed study due to their functional importance.^[19-21]

One of this structures is LF from the axis to sacrum extending downward from the lamina of the respective anatomic segment. [22] The LF is thick and short and is symmetrical on both the left and right sides. On each side, the LF divides into a medial portion and lateral portion. The upper attachment of the medial portion is to the lower half of the ventral

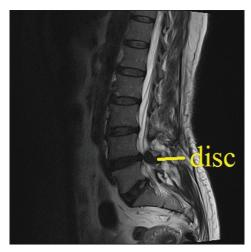

Figure 2: Sagittal images of the case

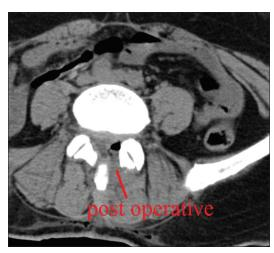

Figure 4: Postoperative computed tomography images of patient

Ozdemir, et al.: Perforation of ligamentum flavum by disc

surface of the lamina, and the attachment of the lateral portion is to the inferior aspect of the pedicle. The medial portion passes to the back of the next lower lamina and attaches to the upper quarter or so of the dorsal surface of that lamina. The lateral portion passes in front of the zygapophysial joint formed by the two vertebrae that the ligament connects. [23] The most lateral fibers extend along the root of the superior articular process as far as the next lower pedicle to which they are attached. [23] This part of the lateral portion of the LF has continuous fibrous connections with the synovium. [23] It attaches to the interspinous ligament medially and the facet capsule laterally. It contains the highest percentage of elastic fibers of any human tissue.[24] The only time, this structure slackens is during extreme extension of the spine. [24] However, our patient did not describe this kind of movement. LF has two layers. This two layer anatomy of ligamentum flavum may have for its perforation. For entering the epidural space, surgeon should remove the superficial layer of the LF, and dissect the deep layer from its attachment to the anterosuperior portion of the caudal lamina, which can best be accomplished with the use of a small angled curette alone or with a Kerrison rongeur. At each level, the LF extends laterally to blend with the facet capsule. [22] The ligamenta are thickest at the lumbar levels. However, our present case indicates that lateral part of flavum may not be as strong as medial part. To the best of our knowledge, this is the first case characterizing the perforation of LF by a lumbar disc fragment. LF undergoes slight fibrotic and chondrometaplastic changes with aging. No peculiar changes occur in patients with disc herniation.^[25] This degenerative process is multifactorial, irreversible and may be associated with a mechanical dysfunction. [26] Our case is 46 years old, has no degenerative, spinal stenosis or age-related changes of her spine. In this case, the LF was perforated by sequestrated disc at the left side. In literature, 61 cases have been reported. As in our case, most of the epidural migration of lumbar disc have occurred on the left side.[27] This point for epidural disc migration is interesting; we agree that this point should be investigated. Human body, which appears symmetrical along the midline grossly, is, in fact, asymmetrical both morphologically and physiologically. Low back pain has long been connected to postural and structural asymmetries.[3,5,28] While externally there is a difference in bilateral dimensions of various body parts and musculature, internally, it is due to asymmetrical positioning of viscera as well as variations in bilateral skeletal dimensions. [3,5,28] More stress and strain on the dominant side may cause differences between the sides, often referred to as directional asymmetry. Wolff's law says bone formation occurs along lines of stress the bones and muscles respond by growing more vigorously and increasing in density on

exposure to repeated high levels of mechanical loading.^[5,28] Asymmetric changes occur in intervertebral disc under asymmetric loading.^[3,28] Left-sided epidural disc herniations in reported human studies may be explained by this way. Asymmetric features of epidural disc migration, and should be investigated, because treatment of spine pathologies should consider anatomic rule.^[29]

Conclusion

Posterior epidural migrated lumbar disc fragments are an extremely rare disorder. To the best of our knowledge, there are no previously reported cases of perforation LF by a posterior epidural migrated sequester disc. We reported the first case in this paper. Our case is important if indeed one is the first to report something and that something is of value.[17,30]

Financial support and sponsorship

Nil.

Conflicts of interest

There are no conflicts of interest.

References

- Solmaz B, Aydin AL, Gomleksiz C, Ataker Y, Oktenoglu T, Sasani M, et al. Current alternatives for treatment of degenerative spinal disc disease. J Spine Neurosurg 2012;1:2.
- Eser B, Sonmez MA, Eser O. Degenerative disc disease and genetics. J Turk Spinal Surg 2013;24:81-96.
- Balik MS, Kanat A, Erkut A, Ozdemir B, Batcik OE. Inequality in leg length is important for the understanding of the pathophysiology of lumbar disc herniation. J Craniovertebr Junction Spine 2016;7:87-90.
- Bhatia PS, Chhabra HS, Mohapatra B, Nanda A, Sangodimath G, Kaul R. Microdiscectomy or tubular discectomy: Is any of them a better option for management of lumbar disc prolapse. J Craniovertebr Junction Spine 2016;7:146-52.
- Kanat A, Yazar U. Spinal surgery and neurosurgeon: Quo vadis? J Neurosurg Sci 2013;57:75-9.
- Kanat A, Yazar U, Kazdal H, Sonmez OF. Introducing a new risk factor for lumbar disc herniation in females: Vertical angle of the sacral curvature. J Korean Neurosurg Soc 2012;52:447-51.
- Bouya SM, Djoubairou BO, Okacha N, Gazzaz M, El Mostarchid B. Posterior epidural migration of lumbar intervertebral fragment: Case report. Pan Afr Med J 2015;21:80.
- Lombardi V. Lumbar spinal block by posterior rotation of anulus fibrosus.
 Case report. J Neurosurg 1973;39:642-7.
- Yolas C, Ozdemir NG, Kanat A, Aydin MD, Keles P, Kepoglu U, et al. Uncovering a new cause of obstructive hydrocephalus following subarachnoid hemorrhage: Choroidal artery vasospasm-related ependymal cell degeneration and aqueductal stenosis-first experimental study. World Neurosurg 2016;90:484-91.
- Kanat A, Balik MS, Kirbas S, Ozdemir B, Koksal V, Yazar U, et al. Paradox in the cubital tunnel syndrome – Frequent involvement of left elbow: First report. Acta Neurochir (Wien) 2014;156:165-8.
- Yolas C, Kanat A, Aydin MD, Altas E, Kanat IF, Kazdal H, et al. Unraveling of the effect of nodose ganglion degeneration on the coronary

Ozdemir, et al.: Perforation of ligamentum flavum by disc

- artery vasospasm after subarachnoid hemorrhage: An experimental study. World Neurosurg 2016:86:79-87.
- Kanat A, Epstein CR. Challenges to neurosurgical professionalism. Clin Neurol Neurosurg 2010;112:839-43.
- Shete KM, Suryawanshi P, Gandhi N. Management of low back pain in computer users: A multidisciplinary approach. J Craniovertebr Junction Spine 2012;3:7-10.
- Bajpai J, Saini S, Singh R. Clinical correlation of magnetic resonance imaging with symptom complex in prolapsed intervertebral disc disease: A cross-sectional double blind analysis. J Craniovertebr Junction Spine 2013;4:16-20.
- Shemshaki H, Nourian SM, Fereidan-Esfahani M, Mokhtari M, Etemadifar MR. What is the source of low back pain? J Craniovertebr Junction Spine 2013;4:21-4.
- Nguyen HS, Doan N, Shabani S, Baisden J, Wolfla C, Paskoff G, et al.
 Upright magnetic resonance imaging of the lumbar spine: Back pain and radiculopathy. J Craniovertebr Junction Spine 2016;7:31-7.
- Akca N, Ozdemir B, Kanat A, Batcik OE, Yazar U, Zorba OU. Describing a new syndrome in L5-S1 disc herniation: Sexual and sphincter dysfunction without pain and muscle weakness. J Craniovertebr Junction Spine 2014;5:146-50.
- Deukmedjian AJ, Cianciabella AJ, Cutright J, Deukmedjian A. Combined transforaminal lumbar interbody fusion with posterolateral instrumented fusion for degenerative disc disease can be a safe and effective treatment for lower back pain. J Craniovertebr Junction Spine 2015;6:183-9.
- Ozturk C, Kanat A, Aydin MD, Yolas C, Kabalar ME, Gundogdu B, et al.
 The impact of L5 dorsal root ganglion degeneration and Adamkiewicz artery vasospasm on descending colon dilatation following spinal subarachnoid hemorrhage: An experimental study; first report. J Craniovertebr Junction Spine 2015;6:69-75.
- Turkmenoglu ON, Kanat A, Yolas C, Aydin MD, Ezirmik N, Gundogdu C.
 First report of important causal relationship between the adamkiewicz
 artery vasospasm and dorsal root ganglion cell degeneration in spinal
 subarachnoid hemorrhage: An experimental study using a rabbit model.

- Asian J Neurosurg 2014. [DOI: 10.4103/1793-5482.145572].
- Yolas C, Kanat A, Aydin MD, Ozturk C, Kabalar E, Akca N, et al. The
 important liaison between the Onuf's nucleus-pudental nerve ganglia
 complex degeneration and urinary retention in spinal subarachnoid
 hemorrhage: An experimental study. World Neurosurg 2016;89:208-14.
- Ozdemir B, Kanat A, Batcik OE, Gucer H, Yolas C. Ligamentum flavum hematomas: Why does it mostly occur in old Asian males? Interesting point of reported cases: Review and case report. J Craniovertebr Junction Spine 2016;7:7-12.
- Asamoto S, Muto J, Jimbo H. Minimally invasive space shuttle laminotomy for degenerative lumbar spinal canal stenosis. J Craniovertebr Junction Spine 2016;7:55-8.
- Ozer AF, Oktenoglu T, Sasani M, Bozkus H, Canbulat N, Karaarslan E, et al. Preserving the ligamentum flavum in lumbar discectomy: A new technique that prevents scar tissue formation in the first 6 months postsurgery. Neurosurgery 2006;59 1 Suppl 1:ONS126-33.
- Postacchini F, Gumina S, Cinotti G, Perugia D, DeMartino C. Ligamenta flava in lumbar disc herniation and spinal stenosis. Light and electron microscopic morphology. Spine (Phila Pa 1976) 1994;19:917-22.
- Tiryaki M, Gul A, Aydogmus E, Aydin OA, Gur E, Suslu HT. Analysis of lumbar discectomy operation in one year. J Turk Spinal Surg 2016;27:91-5.
- Turkoglu E, Karavelioglu E, Oral N, Sanli AM, Sekerci Z. Cauda equina syndrome due to posterior sequestered lumbar disc herniation: A rare case report and MRI finding. J Turk Spinal Surg 2013;24:165-8.
- Kanat A, Yazar U, Ozdemir B, Kazdal H, Balik MS. Neglected knowledge: Asymmetric features of lumbar disc disease. Asian J Neurosurg 2014. [DOI: 10.4103/1793-5482.145573].
- Kasim E, Er U, Simsek S, Kazanci A, Guclu B, Bavbek M. Does short segment lumbar stabilization and fusion accelerate adjacent upper segment instability? J Turk Spinal Surg 2013;24:117 22.
- Kazdal H, Kanat A, Findik H, Sen A, Ozdemir B, Batcik OE, et al.
 Transorbital ultrasonographic measurement of optic nerve sheath diameter for intracranial midline shift in patients with head trauma.
 World Neurosurg 2016;85:292-7.