GLUT-1 Expression in Breast Cancer

Oguzhan OKCU¹ (D), Bayram SEN² (D), Cigdem OZTURK¹ (D), Gulname FINDIK GUVENDI¹ (D), Recep BEDIR¹ (D)

Department of ¹Pathology and ²Biochemistry, Recep Tayyip Erdoğan University Training and Research Hospital, RIZE, TURKEY

ABSTRACT

Objective: Numerous studies have been conducted to predict the prognosis of breast cancers. The effect of glucose transporter protein 1 (GLUT-1), the main carrier protein responsible for glucose transport, was investigated in breast cancer patients.

Material and Method: 170 patients operated for breast carcinoma were included in this study. We analysed the prognostic significance of GLUT-1 immune-expression in 149 patients without neoadjuvant therapy, and in 21 patients with neoadjuvant therapy.

Results: GLUT-1 expression was correlated with poor prognostic factors such as estrogen receptor and progesterone receptor negativity, high Ki-67 proliferation index, and high histological and nuclear grade (p<0.001). GLUT-1 was expressed at a statistically higher rate in invasive ductal carcinomas, compared to invasive lobular carcinomas (p<0.001), and was expressed at a higher rate in luminal B, human epidermal growth factor receptor 2 and triple-negative molecular subtypes compared to luminal A subtype tumors (p<0.001). There was no statistically significant difference between GLUT-1 expression and presence of neoadjuvant therapy. Univariate survival analysis showed high GLUT1 expression was associated with low disease-free survival.

Conclusion: GLUT-1 expression was found to be associated with poor pathological prognostic factors in breast carcinoma patients. The results suggest that GLUT-1 expression can be considered as a prognostic marker in breast cancers, and it may be used as a target molecule in personalized treatment approaches.

Keywords: Breast cancer, Immunohistochemistry, GLUT-1

INTRODUCTION

According to the Globocon 2018 data, breast cancers are the most common cancer in 11 regions worldwide and the first cause of cancer-related deaths in women. Around 2 million new patients and 600,000 deaths were recorded worldwide in 2018 (1).

The most important prognostic factors used in the treatment planning of patients are the TNM staging system and hormone receptor expression profiles (2). A very different prognosis is observed among patients of a similar stage. Therefore, different markers remain the subject of research to identify patients with poor prognosis and to develop new individualized treatment modalities.

Glucose transporter protein 1 (GLUT-1) is the main carrier protein responsible for physiological and pathological glucose transport. The expression of GLUT-1 increases with the effect of hypoxia and decreased oxidative phosphorylation to meet the increasing energy need of tumor cells for proliferation, invasion, and metastasis (3-5).

In our study, we aimed to determine the prognostic significance of GLUT-1 expression in breast cancer

patients, the relationship between GLUT-1 expression level and clinicopathological prognostic parameters, and the effect of neoadjuvant therapy on GLUT-1 expression.

MATERIALS and METHODS

Study Design and Case Selection

Patients treated with invasive breast carcinoma with mastectomy +/- axillary lymph node materials operated in our center between January 2017 and April 2020 were retrospectively scanned from the departmental databases. Paraffin blocks, hematoxylin-eosin slides, and immunohistochemical slides (estrogen receptor (ER), progesterone receptor (PR), human epidermal growth factor receptor 2 (HER 2), Ki-67) were retrieved from the pathology archives. Patients whose materials could not be found, and whose clinical data could not be reached were excluded from the study. A total of 170 female patients were included in the study.

Mastectomy + axillary lymph node dissection was performed in 154 patients, and simple mastectomy in 16 patients. Neoadjuvant chemotherapy treatment was applied in 21 of the patients.

(Turk Patoloji Derg 2022, 38:114-121)	Correspondence: Oguzhan OKCU				
	Recep Tayyip Erdoğan University Training and Research Hospital,				
Received: 15.04.2021 Accepted: 14.08.2021	Department of Pathology, RIZE, TURKEY				
	E-mail: oguzhanokcu@hotmail.com Phone: +90 543 273 19 68				

114 Copyright © 2022 The Author(s). This is an open-access article published by Federation of Turkish Pathology Societies under the terms of the Creative Commons Attribution License which permits unrestricted use, distribution, and reproduction in any medium or format, provided the original work is properly cited. No use, distribution or reproduction is permitted which does not comply with these terms.

Two different study groups were formed according to neoadjuvant treatments. The prognostic significance of GLUT-1 expression and its relationship with clinicopathological parameters were evaluated in the main study group of 149 patients who did not receive neoadjuvant therapy. The effect of neoadjuvant therapy on GLUT-1 expression was evaluated in the second study group consisting of 21 patients who received neoadjuvant therapy.

Slides stained with Hematoxylin-eosin and with immunohistochemical markers for ER (SP1, Ventana), PR (1E2, Ventana), HER2 (4B5, Ventana), and Ki-67 (30-9, Ventana) were re-evaluated and re-scored by 2 pathologists (O.O., Ç.Ö.). For each case, a paraffin block containing sufficient tumor area was determined to apply GLUT-1 immunohistochemical antibody.

Patient Data

Gender, age, survival time, development of metastasis, and data of recurrence were obtained from the hospital and national electronic databases. In addition, pathological data such as tumor diameter, pathological stage, nuclear grade, histological grade, axillary lymph node metastasis were obtained from the pathology reports.

Outcomes

Disease-free survival is defined as the time to clinical, radiological, or pathological metastasis/recurrence after major surgery or the time to the last follow-up. Unfortunately, we could not analyze overall survival due to the short followup period.

Histopathological and Immunohistochemical Staining

A 4 µm section from each formalin-fixed, paraffinembedded tumor tissue block containing all morphological features of the tumor was selected for the study. Colon carcinoma tissue was added as the positive control, and benign breast parenchyma was designated as the negative control. The Ventana Medical System (SN: 714592, Ref: 750-700 Arizona, USA) automated immunohistochemistry device was used. Immunohistochemical staining was performed using UltraView Universal DAB Detection Kit (REF: 760-500, Ventana), and GLUT1 antibody (PA1-46152, 1/200 diluted, GLUT1 Rabbit Polyclonal Antibody).

The cytoplasmic and membranous staining pattern was accepted as positive staining for the GLUT-1 antibody. Specimens were scored according to the intensity of staining (0- no staining; 1- weak; 2- moderate; 3- strong), and the extent of tumor cells stained (<10% were scored as 0; 10-25% as 1 point; 26-50% as 2 points; and > 50% as 3 points).

After the evaluation, intensity and extensity scores were summed up for statistical analysis, and > 2 points were accepted as positive while ≤ 2 points were considered as negative GLUT-1 final scores (6) (Figure 1A-D).

Patients with a staining prevalence of more than 1% for ER and PR were accepted as positive. Patients with complete membranous staining in more than 10% tumor cells for HER 2 were accepted as score 3 (positive), weak to moderate complete membrane staining in more than 10% of tumor cells, or complete membrane staining in less than 10% of tumor cells were accepted as score 2. More than 10% incomplete weak membranous staining and no staining were considered negative. (7,8). Since additional studies such as SISH and FISH could not be performed at our center, cases with a HER2 score of 2 were classified as HER2 status unknown. The Ki-67 proliferation index was evaluated in the area where the hot spot staining was observed. A Ki-67 proliferation index ≥14% were considered as high, and <14% were considered as low Ki-67 proliferation index (9).

The patients were divided into surrogate subtypes (luminal A (LA)(ER+, PR+/-, HER2 -, low Ki-67), luminal B (LB)(ER+, PR+/-, HER2+ or ER+, PR+/-, HER2-, high Ki-67), HER2 (ER-,PR-, HER2+), and triple-negative (TN)(ER-, PR-, HER2-)) according to the ER, PR, HER2, and Ki-67 immunohistochemical marker staining patterns (10,11). All patients were divided into histological types according to the World Health Organization breast cancer classification (11), and graded according to the Nottingham histological grade scoring system (12).

Statistical Analysis

Statistical analysis was performed using SPSS version 21 software. The compliance of numerical variables to a normal distribution was evaluated using the Kolmogorov-Smirnov test and histogram graphics. Continuous variables not conforming to a normal distribution were compared between groups using the Mann-Whitney U test. Whether there was a difference between the groups in terms of categorical variables was evaluated using the Chi-square (Pearson Chi-square, Linear-by-linear association) and Fisher's Exact tests. Clinicopathological variables predicting disease-free survival was investigated by univariate analyzes using the Log-rank test and Cox regression analysis. Variables with p<0.2 as determined by univariate analyses were selected as covariates, and independent risk factors predicting disease-free survival were analyzed using the backward method Cox regression analysis. Survival rates were calculated by Kaplan-Meier survival analysis. For statistical significance, the p value was set as <0.05.

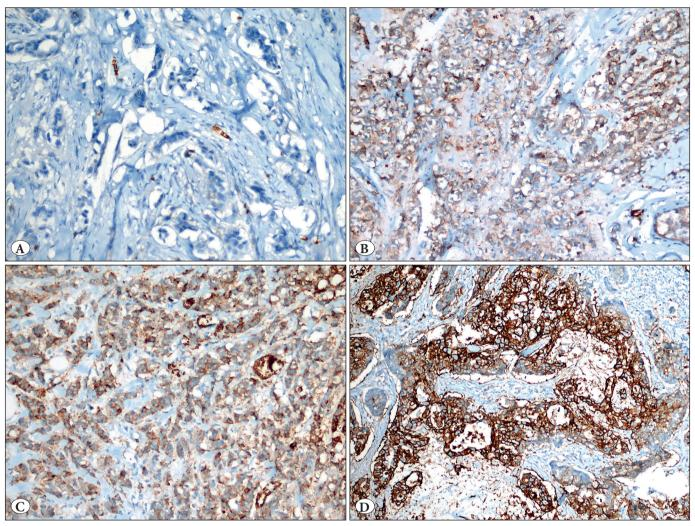

Figure 1: A) No staining with GLUT-1 antibody (GLUT x400), **B)** Weak intensity of GLUT-1 immunoreactivity (GLUT x200), **C)** Moderate intensity of GLUT-1 immunoreactivity (GLUT x200), **D)** Strong intensity of GLUT-1 immunoreactivity in tumor (GLUT x200).

RESULTS

General Characteristics

The mean age of the 149 patients was 59.4 (range, 31-91). The tumor size was 0.5-14 cm, and the mean tumor diameter was 2.72 cm. 116 of the patients were invasive ductal carcinomas (IDC), 9 were invasive lobular carcinomas (ILC), 5 were mixed (ductal and lobular), and 19 were other types (tubular, mucinous, micropapillary, metaplastic carcinomas) of invasive breast carcinomas. The clinicopathological features of the patients are shown in Table I.

GLUT-1 Expression and Clinicopathological Features

GLUT-1 expression was positive in 53% (79/149) of the patients. According to histological types and molecular surrogate subtypes, GLUT-1 was expressed at a statistically

higher rate in IDC patients compared to ILC (p < 0.001) (Figure 2A-D). GLUT1 was expressed at a higher rate in Luminal B, HER 2 and triple negative subtypes, compared to the Luminal A subtype cases (p < 0.001).

GLUT-1 expression was positively correlated with poor prognostic factors such as ER and PR negativity, high Ki-67 proliferation index, and high histological and nuclear grade (p <0.001) (Table I).

No statistically significant difference was found between GLUT-1 expression, and presence of neoadjuvant chemotherapy (Table II).

GLUT-1 Expression and Survival Analysis

The follow-up periods of the patients varied between 8 to 47 months (median 26 months). In the survival analysis, disease-free survival (DFS) durations were found to be

Table I: Association of glucose transporter protein 1 (GLUT-1) expression with clinicopathological parameters in 149 patients who did not receive neoadjuvant therapy.

		GLU	JT-1	
Variables		Negative	Positive	
		Count (%)	Count (%)	p value*
	<2 cm	29 (41.4)	21 (26.6)	0.13
Diameter	2-5 cm	35 (50)	52 (65.8)	
	> 5 cm	6 (8.6)	6 (7.6)	
	LA	48 (70.6)	17 (21.5)	< 0.001
Molecular surrogate subtypes**	LB	19 (27.9)	47 (59.5)	
Molecular surrogate subtypes	HER 2	1 (1.5)	7 (8.9)	
	TN	0 (0)	8 (10.1)	
	IDC	46 (65.7)	70 (88.6)	0.005
Listalogia true a	ILC	8 (11.4)	1 (1.3)	
Histologic type	Mixed	3 (4.3)	2 (2.5)	
	Others	13 (18.6)	6 (7.6)	
Estregen Desenter	Negative	1 (1.4)	16 (20.3)	< 0.001
Estrogen Receptor	Positive	69 (98.6)	63 (79.7)	
D	Negative	3 (4.3)	29 (36.7)	< 0.001
Progesterone Receptor	Positive	67 (95.7)	50 (63.3)	
	Low	53 (75.7)	16 (21.1)	< 0.001
Ki-67**	High	17 (24.3)	60 (78.9)	
	Negative	59 (84.3))	54 (68.4)	0.004
HER 2	Positive	6 (8.6)	23 (29.1)	
	Unknown	5 (7.1)	2 (2.5)	
	1	9 (12.9)	1 (1.3)	< 0.001
Nuclear Grade	2	58 (82.9)	58 (73.4)	
	3	3 (4.3)	20 (25.3)	
	1	12 (17.1)	1 (1.3)	< 0.001
Histological Grade	2	55 (78.6)	59 (74.7)	
-	3	3 (4.3)	19 (24.1)	
	No	40 (57.1)	42 (53.2)	0.626
Angiolymphatic Invasion	Yes	30 (42.9)	37 (46.8)	
	No	47 (67.1)	56 (70.9)	0.622
Perineural Invasion	Yes	23 (32.9)	23 (29.1)	
	No	54 (77.1)	70 (88.6)	0.062
Multicentricity	Yes	16 (22.9)	9 (11.4)	
	No	36 (57.1)	35 (47.3)	0.25
Lymph node metastasis	Yes	27 (42.9)	39 (52.7)	
	No	68 (97.1)	69 (87.3)	0.035
Metastasis	Yes	2 (2.9)	10 (12.7)	
	No	69 (98.6)	77 (97.5)	1.000
Death	Yes	1 (1.4)	2 (2.5)	

 * P value below 0.05 is statistically significant

** We had missing data for some variables (3 patients for Ki-67 immunohistochemistry and 2 patients for molecular surrogate subtypes)

*** LA: Luminal A, LB: Luminal B, HER 2: Human epidermal growth factor receptor 2, IDC: Invasive ductal carcinomas, ILC: Invasive lobular carcinoma

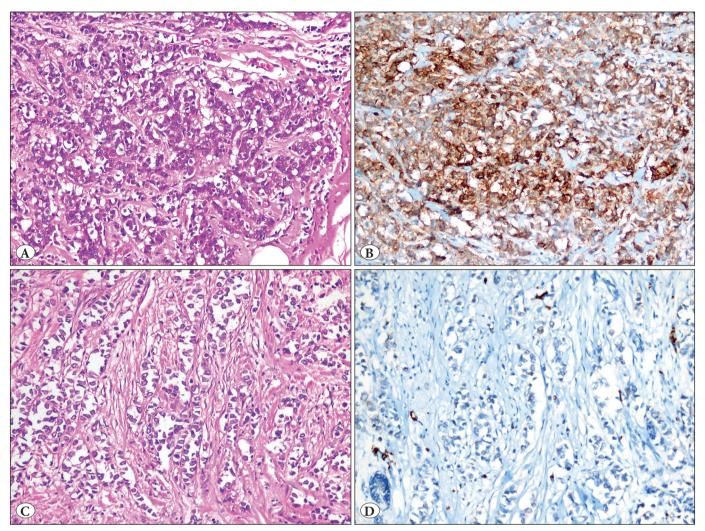

Figure 2: A) Invasive ductal carcinoma, intermediate nuclear grade (HE x200), **B)** Strong intensity of GLUT-1 immunoreactivity in invasive ductal carcinoma (GLUT x200), **C)** Invasive lobular carcinoma (HE x200), **D)** No staining with GLUT-1 in invasive lobular carcinoma (GLUT x200).

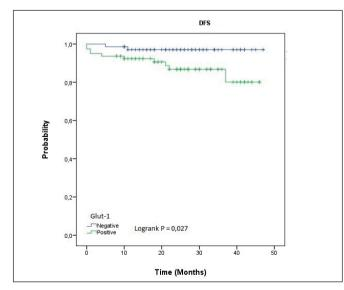

Figure 3: Kaplan-Meier disease free survival by GLUT-1 expression.

significantly shorter in patients with GLUT-1 expression compared to patients without GLUT-1 expression (40,65 months (95% CI: 37.57-43.79) vs. 45.86 months (95% CI 44.26-47.42) (log-rank p: 0.027) (Figure 3). Although DFS was shorter in patients with GLUT-1 positivity in univariate analysis; multivariant analysis revealed only size (>5 cm vs <2 cm) (HR: 31.376; 95% CI: 3.36- 292.968), and Ki-67 level (HR: 7.61; 95% CI: 1.478- 39.192) to predict low DFS (Table III, IV).

DISCUSSION

Glucose metabolism is one of the most significant steps in regulating cellular and systemic homeostasis and tumor carcinogenesis. Glucose transporter protein families provide glucose uptake from the systemic circulation into the cell (5,13,14). GLUT-1 is the main carrier protein found in many cells responsible for physiological and pathological

Table II: Glucose transporter protein 1 (GLUT-1) expression rates by neoadjuvant treatment status.

GLUT-1					
		Negative	Positive	Total	p value*
Neoadjuvant	No, n (%)	70 (47)	79 (53)	149	0.112
chemotherapy	Yes, n (%)	6 (28.6)	15 (71.4)	21	

* P value below 0.05 is statistically significant

Table III: Univariate analysis results of clinicopathological variables associated with disease-free survival.

Variables	В	CE.	Wald	р	IID	95.0% CI for HR	
	В	SE			HR	Lower	Upper
Age	0.017	0.022	0.636	0.425	1.018	0.975	1.062
GLUT-1	1.551	0.775	4.007	0.045	4.715	1.033	21.523
Estrogen Receptor	-1.526	0.615	6.152	0.013	0.217	0.065	0.726
Progesterone Receptor	1.425	0.578	6.072	0.014	4.159	1.339	12.923
Ki-67	1.658	0.776	4.564	0.033	5.251	1.147	24.043
Diameter (> 5 cm vs. <2 cm)	3.109	1.122	7.684	0.006	22.399	2.486	201.814
HER 2	-0.993	1.045	0.904	0.342	0.37	0.048	2.87
Angiolymphatic Invasion	0.598	0.588	1.037	0.309	1.819	0.575	5.756
Perineural Invasion	0.935	0.578	2.615	0.106	2.547	0.82	7.91
Lymph Node Metastasis	0.68	0.63	1.165	0.28	1.974	0.574	6.792
Multicentricity	-0.76	1.045	0.53	0.467	0.467	0.06	3.625

* Cox regression analysis

Table IV: Independent risk factors associated with disease-free survival (Multivariate analysis).

•									
	В	SE	Wald	n	HR -	95.0% CI for HR			
	D			р		Lower	Upper		
Diameter			15.772	0					
2-5 cm vs <2 cm	0.969	1.086	0.795	0.372	2.635	0.313	22.152		
>5 cm vs <2 cm	3.446	1.14	9.14	0.003	31.376	3.36	292.968		
Ki 67	2.029	0.836	5.889	0.015	7.61	1.478	39.192		

* Cox regression model

glucose uptake. Their values in these cells change under physiological and pathological conditions. Especially the inhibition and activation of *RAS*, *SRC*, *c-MYC* and *P53* genes were associated with GLUT-1 expression levels (15,16). In non-neoplastic_cells, the *p53* gene has been reported to inhibit GLUT-1 and GLUT-4, and the mutation in the *p53* gene has been reported to accelerate glucose transport for tumor cells by increasing the function of GLUT (17,18).

Various studies have shown that the use of GLUT-1 antibodies provides a reduction in tumor size as a result of apoptosis, and some molecules have an antiproliferative effect on tumor cells by causing GLUT-1 inhibition (19-21). This situation reveals the close connection between

carcinogenesis and glucose metabolism of tumoral cells via glucose transporter proteins, and shows that glucose transporter proteins may be target molecules in cancer therapy. Targeting this pathway may lead to significant results in cancer treatment. In addition to these promising findings of GLUT-1 expression in cancer treatment, it has been also reported that GLUT-1 expression can be used diagnostically to differentiate benign and malignant urothelial tumors (22).

The prognostic significance of GLUT-1 expression in different cancer types such as osteosarcoma, gastric adenocarcinoma, esophagus adenocarcinoma, pancreatic carcinoma, lung carcinoma, oral squamous cell carcinoma, endometrial adenocarcinoma has been reported in numerous studies (23-30).

In the meta-analysis of Deng et al. (31), consisting of 1861 breast cancer patients, high GLUT-1 expression levels correlated with high histological grade, negative ER and PR, and low survival times. In addition, Krzeslak et al. (32) reported that GLUT-1 expression was observed in 50% of breast carcinoma patients and that GLUT-1 expression was detected at a higher rate in poorly differentiated tumors than well-differentiated tumors. Kang et al. (33) reported that GLUT-1 expression was associated with negative ER, PR, and high nuclear grade and poor prognosis in breast carcinoma patients. Hussein et al. (34) found higher GLUT-1 expression levels in IDC patients compared to ILC and mixed ductal and lobular carcinoma patients. In the same study, GLUT-1 expression was found to be associated with basal phenotype breast carcinoma with high histological grade, negative ER and PR, and high p53 expression level.

Similar to the studies reported in the literature, GLUT-1 expression was higher in Luminal B, HER2 and, triple negative subtypes compared to Luminal A subtype cases in our study. Additionally, GLUT-1 expression was found to be statistically correlated with poor prognostic parameters such as high histological and nuclear grade, negative ER and PR expression, and high Ki-67 proliferation index. In the survival analysis, disease-free survival (DFS) durations were found to be significantly shorter in patients with GLUT-1 expression. GLUT-1 expression was not associated with tumor size, axillary lymph node metastasis, angiolymphatic invasion, perineural invasion, and multicentricity variables.

These findings suggest that the evaluation of GLUT-1 expression in breast cancers may be a promising parameter. However, studies with larger cohorts and longer follow-up periods are necessary in order to bring GLUT1 expression analysis to daily practice.

In our study, GLUT-1 expression was found to be statistically significantly lower in ILC patients compared to IDC patients. The reasons for this result might be the energy metabolism mediated by a different glucose transporter protein in the development of ILC or low GLUT-1 levels that cannot be evaluated immunohistochemically in ILC cases.

To our knowledge, there is no study investigating the relationship between GLUT-1 expression and neoadjuvant therapy in breast cancer patients. In our study, GLUT-1 expression was compared in two groups; patients with or without neoadjuvant therapy. Although GLUT-1 expression was higher in patients receiving neoadjuvant

therapy (71.4% vs. 54%), no significant difference was observed between these two groups. The reason might be that current neoadjuvant therapy applications have no affect over GLUT-1, or the small number of patients with neoadjuvant therapy in our study.

However, there are limitations in our study in this regard. In order to determine the relationship between GLUT-1 expression and neoadjuvant therapy, the comparison of GLUT-1 expression between the pretreatment core biopsy and post-treatment surgical materials may be more decisive. This was not in the design of our study.

CONCLUSION

In our study, GLUT-1 expression was associated with pathological poor prognostic factors such as high histological and nuclear grade, ER and PR negativity, and low disease-free survival in breast carcinoma patients. These results suggest that GLUT-1 expression can be considered as a prognostic marker in breast cancers. It can be a promising target molecule for personalized treatment approaches. However, for the GLUT-1 molecule to be used in daily practice as a prognostic marker, our results should be supported by studies with longer follow-up periods and larger cohorts.

Conflict of Interest

Authors declare no conflict of interest.

Authorship Contributions

Concept: OO, RB, Design: OO, BŞ, Data collection or processing: OO, BŞ, ÇÖ, GFG, Analysis or Interpretation: OO, RB, BŞ, GFG, Literature search: OO, ÇÖ, BŞ, Writing: OO, ÇÖ, Approval: OO, RB, ÇÖ, GFG, BŞ.

REFERENCES

- Ferlay J, Colombet M, Soerjomataram I, Mathers C, Parkin DM, Piñeros M. Estimating the global cancer incidence and mortality in 2018: GLOBOCAN sources and methods. Int J Cancer. 2019;144:1941-53.
- 2. Li J, Chen Z, Su K, Zeng J. Clinicopathological classification and traditional prognostic indicators of breast cancer. Int J Clin Exp Pathol. 2015;8:8500-5.
- 3. Chiche J, Brahimi-Horn MC, Pouysségur J. Tumour hypoxia induces a metabolic shift causing acidosis: A common feature in cancer. J Cell Mol Med. 2010;14:771-94.
- Ancey PB, Contat C, Meylan E. Glucose transporters in cancerfrom tumor cells to the tumor microenvironment. FEBS J. 2018;285:2926-43.
- 5. Pragallapati S, Manyam R. Glucose transporter 1 in health and disease. J Oral Maxillofac Pathol. 2019;23:443-9.

- 6. Zhou JC, Zhang JJ, Zhang W, Ke ZY, Ma LG, Liu M. Expression of GLUT-1 in nasopharyngeal carcinoma and its clinical significance. Eur Rev Med Pharmacol Sci. 2017;21:4891-5.
- Fitzgibbons PL, Dillon DA, Alsabeh R, Berman MA, Hayes DF, Hicks DG. Template for reporting results of biomarker testing of specimens from patients with carcinoma of the breast. Arch Pathol Lab Med. 2014;138:595-601.
- Allison KH, Hammond MEH, Dowsett M, McKernin SE, Carey LA, Fitzgibbons PL. Estrogen and progesterone receptor testing in breast cancer: ASCO/CAP Guideline Update. J Clin Oncol. 2020;38:1346-66.
- 9. Cirqueira MB, Moreira MA, Soares LR, Cysneiros MA, Vilela MH, Freitas-Junior R. Effect of Ki-67 on immunohistochemical classification of luminal a to luminal B subtypes of breast carcinoma. Breast J. 2015;21:465-72.
- Bandyopadhyay S, Bluth MH, Ali-Fehmi R. Breast carcinoma: Updates in molecular profiling 2018. Clin Lab Med. 2018;38:401-20.
- Rakha EA, Allison KH, Ellis IO, Horii R, Masuda S, Penault-Llorca F, et al. Invasive breast carcinoma: General overview. In: Lokuhetty D, White VA, Watanabe R, Cree IA, editors. Breast Tumours, WHO Classification of Tumours. 5 ed. Lyon: IARC; 2019.82-101.
- Elston CW, Ellis IO. Pathological prognostic factors in breast cancer. The value of histological grade in breast cancer: Experience from a large study with long-term follow-up. Histopathology. 1991;19:403-10.
- Rastogi K, Singh L, Khan NA, Goyal S, Khatri A, Gupta N. Benign vascular anomalies: A transition from morphological to etiological classification. Ann Diagn Pathol. 2020;46:151506.
- 14. Thorens B, Mueckler M. Glucose transporters in the 21st Century. Am J Physiol Endocrinol Metab. 2010;298: E141-5.
- Zhao M, Zhang Z. Glucose transporter regulation in cancer: A profile and the loops. Crit Rev Eukaryot Gene Expr. 2016;26:223-38.
- Macheda ML, Rogers S, Best JD. Molecular and cellular regulation of glucose transporter (GLUT) proteins in cancer. J Cell Physiol. 2005;202:654-62.
- Ramos H, Calheiros J, Almeida J, Barcherini V, Santos S, Carvalho ATP. SLMP53-1 inhibits tumor cell growth through regulation of glucose metabolism and angiogenesis in a P53dependent manner. Int J Mol Sci. 2020;21:596.
- 18. de la Torre AJ, Rogoff D, White PC. P53 and cellular glucose uptake. Endocr Res. 2013;38:32-9.
- Rastogi S, Banerjee S, Chellappan S, Simon GR. Glut-1 antibodies induce growth arrest and apoptosis in human cancer cell lines. Cancer Lett. 2007;257:244-51.
- Wu Q, Ba-Alawi W, Deblois G, Cruickshank J, Duan S, Lima-Fernandes E. GLUT1 inhibition blocks growth of RB1-positive triple negative breast cancer. Nat Commun. 2020;11:4205.

- 21. Zambrano A, Molt M, Uribe E, Salas M. Glut 1 in cancer cells and the inhibitory action of resveratrol as a potential therapeutic strategy. Int J Mol Sci. 2019;20:3374.
- Boyaci C, Behzatoğlu K. Diagnostic value of glucose transporter 1 (GLUT-1) expression in nested variant of urothelial carcinoma. Turk Patoloji Derg. 2019;35:22-7.
- 23. Fan J, Mei J, Zhang MZ, Yuan F, Li SZ, Yu GR. Clinicopathological significance of glucose transporter protein-1 overexpression in human osteosarcoma. Oncol Lett. 2017;14:2439-45.
- 24. Berlth F, Mönig S, Pinther B, Grimminger P, Maus M, Schlösser H. Both GLUT-1 and GLUT-14 are independent prognostic factors in gastric adenocarcinoma. Ann Surg Oncol. 2015;22(Suppl 3): S822-31.
- 25. Yin C, Gao B, Yang J, Wu J. Glucose transporter-1 (GLUT-1) expression is associated with tumor size and poor prognosis in locally advanced gastric cancer. Med Sci Monit Basic Res. 2020;26: e920778.
- 26. Chiba I, Ogawa K, Morioka T, Shimoji H, Sunagawa N, Iraha S. Clinical significance of GLUT-1 expression in patients with esophageal cancer treated with concurrent chemoradiotherapy. Oncol Lett. 2011;2:21-8.
- Basturk O, Singh R, Kaygusuz E, Balci S, Dursun N, Culhaci N. GLUT-1 expression in pancreatic neoplasia: Implications in pathogenesis, diagnosis, and prognosis. Pancreas. 2011;40:187-92.
- Koh YW, Lee SJ, Park SY. Differential expression and prognostic significance of GLUT1 according to histologic type of non-smallcell lung cancer and its association with volume-dependent parameters. Lung Cancer. 2017;104:31-7.
- 29. Harshani JM, Yeluri S, Guttikonda VR. Glut-1 as a prognostic biomarker in oral squamous cell carcinoma. J Oral Maxillofac Pathol. 2014;18:372-8.
- 30. Khabaz MN, Qureshi IA, Al-Maghrabi JA. GLUT 1 expression is a supportive mean in predicting prognosis and survival estimates of endometrial carcinoma. Ginekol Pol. 2019;90:582-8.
- Deng Y, Zou J, Deng T, Liu J. Clinicopathological and prognostic significance of GLUT1 in breast cancer: A meta-analysis. Medicine (Baltimore). 2018;97:e12961.
- 32. Krzeslak A, Wojcik-Krowiranda K, Forma E, Jozwiak P, Romanowicz H, Bienkiewicz A, Brys M. Expression of GLUT1 and GLUT3 glucose transporters in endometrial and breast cancers. Pathol Oncol Res. 2012;18:721-8.
- 33. Kang SS, Chun YK, Hur MH, Lee HK, Kim YJ, Hong SR. Clinical significance of glucose transporter 1 (GLUT1) expression in human breast carcinoma. Jpn J Cancer Res. 2002;93:1123-8.
- Hussein YR, Bandyopadhyay S, Semaan A, Ahmed Q, Albashiti B, Jazaerly T. Glut-1 expression correlates with basal-like breast cancer. Transl Oncol. 2011;4:321-7.