

Renal Failure



ISSN: 0886-022X (Print) 1525-6049 (Online) Journal homepage: https://www.tandfonline.com/loi/irnf20

Whortleberry protects kidney against the cisplatininduced nephrotoxicity: an experimental study

Huseyin Eren, Hasan Riza Aydin, Levent Tumkaya, Ilke Onur Kazaz, Yildiray Kalkan, Seher Nazli Kazaz, Tolga Mercantepe, Mustafa Ozan Horsanali & Adnan Yilmaz

To cite this article: Huseyin Eren, Hasan Riza Aydin, Levent Tumkaya, Ilke Onur Kazaz, Yildiray Kalkan, Seher Nazli Kazaz, Tolga Mercantepe, Mustafa Ozan Horsanali & Adnan Yilmaz (2018) Whortleberry protects kidney against the cisplatin-induced nephrotoxicity: an experimental study, Renal Failure, 40:1, 466-474, DOI: 10.1080/0886022X.2018.1500292

To link to this article: https://doi.org/10.1080/0886022X.2018.1500292

9	© 2018 The Author(s). Published by Informa UK Limited, trading as Taylor & Francis Group.	Published online: 21 Aug 2018.
	Submit your article to this journal $oldsymbol{C}^{\!\!\!\!T}$	Article views: 1024
Q	View related articles 🗹	Usew Crossmark data ☑
2	Citing articles: 4 View citing articles 🗹	

Taylor & Francis Taylor & Francis Group

LABORATORY STUDY



Whortleberry protects kidney against the cisplatin-induced nephrotoxicity: an experimental study

Huseyin Eren^a , Hasan Riza Aydin^b , Levent Tumkaya^c, Ilke Onur Kazaz^d, Yildiray Kalkan^c, Seher Nazli Kazaz^e, Tolga Mercantepe^c, Mustafa Ozan Horsanali^f and Adnan Yilmaz^g

^aUrology Department, Recep Tayyip Erdogan University School of Medicine, Rize, Turkey; ^bUrology Department, Kanuni Training and Research Hospital, Medical Science University School of Medicine, Trabzon, Turkey; ^cHistology and Embryology Department, Recep Tayyip Erdogan University School of Medicine, Rize, Turkey; dUrology Department, School of Medicine, Karadeniz Technical University, Trabzon, Turkey; ^eMedical Oncology Department, Kanuni Training and Research Hospital, Trabzon, Turkey; ^fUrology Department, Recep Tayyip Erdogan University Training and Research Hospital, Rize, Turkey; ⁹Biochemistry Department, Recep Tayyip Erdogan University School of Medicine, Rize, Turkey

ABSTRACT

Purpose: This study investigated the antioxidant effects of whortleberry against cisplatin-induced nephrotoxicity in rats.

Material and methods: This study included 48 female Sprague-Dawley rats weighing 263.68 ± 8.29 g. The rats were divided into the following six groups, with eight rats in each group: control, ethanol control, whortleberry control, cisplatin control, 16 mg/kg cisplatin +100 mg/kg whortleberry, and 16 mg/kg cisplatin +200 mg/kg whortleberry groups. Biochemical analysis was performed by measuring total oxidant status and total antioxidant status, histopathological analysis was performed by calculating proximal and distal tubule areas (µm²), and immunohistochemical analysis was performed by determining anti-Caspase-3 immunostaining. Differences among the groups were examined using one-way analysis of variance, and p < .05was considered statistically significant.

Results: Cisplatin treatment decreased the total antioxidant status and increased the total oxidant status and Caspase-3 level. Moreover, it resulted in the dilatation, vacuolization and loss of tubular epithelial cells; and glomerular degeneration and edema in the kidney tissues (p < .05). Treatment with 100 and 200 mg whortleberries increased the total antioxidant status; decreased the total oxidant status and Caspase-3 level and ameliorated distal and proximal tubule degeneration, glomerular degeneration and edema in the kidney tissues (p < .05).

Conclusions: Our results indicate that the antioxidant effects of the whortleberry decrease cisplatin-associated nephrotoxicity.

ARTICLE HISTORY

Received 11 July 2017 Revised 27 November 2017 Accepted 15 March 2018

KEYWORDS

Cisplatin; nephrotoxicity; kidney; total antioxidant status; total oxidant status; whortleberry

Introduction

Cisplatin is a chemotherapeutic agent used against solid tumors such as small cell-lung, obstetric, urogenital, breast, and neck cancer [1,2]. Not only it has significant anticancer activity but also it has side effects like nephrotoxicity, ototoxicity, neurotoxicity, and hepatotoxicity and these side effects could limit the using of

As we know that cisplatin generally accumulates in the proximal tubule cells and damages it by the via cellular necrosis, a decrease of microvillus, difference of lysosomes, and mitochondrial vacuolization [4]. At the same time, cisplatin causes lipid peroxidation and changes the amount of glutathione which results in

nephrotoxicity in the kidney [5]. Although it is not still known how cisplatin causes the nephrotoxicity, it is blamed that its nephrotoxicity associated with free radical-mediated oxidative damage, reducing glutathione levels, and macromolecule synthesis in kidneys [6].

Nowadays, nutritionists are studying on avoiding harmful effects of oxygen molecules which impair oxidation processes of human bodies [7]. Different studies have demonstrated that antioxidants could prevent free radicals formation or reduce the producing of free radicals by disrupting oxidation chain reactions [8-10]. Antioxidants impair free radicals formations and lipid peroxidation. As a result, reducing lipid peroxidation via impairs the generation of free radicals and reduces

Table 1. Experimental study.

·	
Group	Rat numbers
Control	8
Ethanol	8
Whortleberry 100 mg	8
Cisplatin	8
Cisplatin + Whortleberry 100 mg-treated	l 8
Cisplatin + Whortleberry 200 mg-treated	l 8

damages induced by enzymes [11]. It was demonstrated that all bilberries (Vaccinium myrtillus) and one of its member whortleberry (V. myrtillus L.) have the high antioxidative capacity, decrease low-density lipoprotein oxidation, and vasoprotective anti-inflammatory activity [12,13]. In addition, whortleberry reduces nitric oxide (NO) levels as well [13]. Bilberry's antioxidant effects are associated with its anthocyanin contents [14]. Anthocyanin reduces free radicals, prevents NO formation, decreases oxidative stress, reduces malondialdehyde (MDA), decreases advanced oxidation protein products (AOPP), and stabilizes physiological functions in the normal range [15-18].

Bilberries like whortleberries are grown and consumed excessively in our region (Rize, Turkey) because of its geographical and climatic conditions. Therefore, we examined the beneficial effects of the extract of these fruits in the present study. The present study investigated the antioxidant effects of whortleberry against cisplatin-induced nephrotoxicity in rats by performing biochemical, histopathological, and immunohistochemical analyses.

Material and method

Sprague Dawley female rats about 3-5 months and weighing 263.68 ± 8.29 g were procured from Recep Tayyip Erdogan University Animal Care and Research Unit. All animals received humane care according to the criteria outlined in the 'Guide for the Care and Use of Laboratory Animals' prepared by the National Academy of Sciences and published by the National Institutes of Health. The study was approved by Recep Tayyip Erdogan University Animal Ethical Committee (ID: 2016/7).

Study design

Animals care was performed in Recep Tayyip Erdogan University Animal Care and Research Unit. All animals were maintained and fed in a sterile, 55-60% humidity, the temperature of $22 \pm 3^{\circ}$ C, 12 h light, and 12 h dark experimental animal unit environment. Rats were allowed access to commercially available standard rat chow (Bayramoğlu Feed and Flour Industry Trading Corporation Erzurum, Turkey) and tap water ad libitum

along the experiment. After sufficient time to comply with the laboratory conditions, 48 experimental animals were divided randomly into six groups (Table 1).

Anesthesia was performed to all experimentals with intraperitoneal Ketamine 50 mg/kg hydrochloride (Ketalar[®], Eczacibası Parke-Davis, Istanbul, Turkey) and 10 mg/kg intraperitoneal Xylazine HCl (Alfazyne[®], Alfasan International BV Woerden, Holland). All groups were fed by oral distilled water daily for eight days. Group 1 was determined as a control group (n = 8). No drugs were injected except for the drugs used for anesthesia. Group 2 was determined as ethanol control group (n = 8). Whortleberry extract dissolved in the ethanol. This group received only intraperitoneal ethanol daily for eight days. Group 3 was determined as whortleberry control group (n = 8). This group received only intraperitoneal whortleberry extract 100 mg/kg which was dissolved in ethanol daily for eight days. Group 4 was determined as cisplatin control group (n=8). 16 mg/kg single dose cisplatin (Cisplatin DBL 100 mg/100 mL vial, Orna Ilac, Istanbul) was given intraperitoneally on the 5th day [1,19]. Group 5 was determined as 16 mg/kg cisplatin +100 mg/kg whortleberry group (n = 8).

100 mg/kg whortleberry extract intraperitoneally was given daily for eight days and 16 mg/kg single dose cisplatin was given intraperitoneally on the 5th day [13, 20]. Group 6 was determined as 16 mg/kg cisplatin $+200 \,\mathrm{mg/kg}$ whortleberry group (n=8). $200 \,\mathrm{mg/kg}$ whortleberry extract intraperitoneally was given daily for eight days and 16 mg/kg single dose cisplatin was given intraperitoneally on the 5th day [13,20].

Preparation of the whortleberry extract

Whortleberry extract (Bilberry [Vaccinium myrtillus] Herbal Liquids, Health Aid, England) containing a mix of half distilled water and half ethanol with 330 mg/ml of whortleberry extract was used as a nutritional support product. The product was extra-diluted in sterile conditions with a mix of half distilled water and half ethanol to achieve a whortleberry concentration of 50 mg/ml.

Biochemical analysis procedure

The kidneys were removed from the abdominal cavities of the rats. Then, they were washed in ice-cold phosphate-buffered saline (PBS). All kidney samples were weighed and homogenized in PBS (pH 7.4) for five minutes. The ratio of tissue weight to homogenization buffer was 1:10. The homogenates were centrifuged at $2717 \times q$ for 20 min at 4 °C. Part of the resulting supernatants was used for the determination of Total

Figure 1. Proximal and distal tubules area (µm2) were calculated using The Olympus DP2-BSW (Ver.2.1 to Ver.2.2, Build 6212, Tokyo, Japan) software system.

Antioxidant Status (TAS) and Total Oksidant Status (TOS) by autoanalyzer Architect c16000 Autoanalyzer, Abbott Diagnostics, Waltham, MA [21,22].

Histopathological analysis procedure

The kidney was fixed in 10% neutral formaldehyde. After the fixation, specimens were dehydrated in an ascending series of alcohol, cleared in xylene, and embedded in paraffin by routine laboratory methods. Preparations of sections were stained with H&E and analyzed by a two blinded histologist to the study groups under a light microscope (DM6200, Leica, Wetzlar, Germany). The findings observed in the photos were taken with the Olympus DP20 camera [22].

Immunohistochemistry (IHC) analysis procedure

Following steps were performed for Caspase 3 staining: the sections were deparaffinized and treated with proteinase K solution (20 µg/mL in PBS, Abcam, UK), washed in distilled water, and immersed in 3% hydrogen peroxide. After several washes with PBS (10×, pH 6.0, ab128983, Abcam, UK), the sections were immersed in an equilibration buffer. Sections were incubated with Caspase-3 (1:200, Abcam Rabbit polyclonal to active Caspase-3, Abcam, UK). After several washes, all sections were incubated in secondary antibody [Mouse and Rabbit Specific HRP/DAB (ABC) Detection IHC kit (ab64218, Abcam, UK)], and then all sections were incubated in anti-digoxigenin-peroxidase. The reaction was revealed with 0.06% 3, 3-diaminobenzidine tetrahydrochloride (Sigma Chemical, St. Louis, MO) in PBS and the sections were counterstained with Harris hematoxylin [22].

Quantitative analysis

In this study, the proximal and distal tubules area measurement (µm²) were calculated using The Olympus DP2-BSW (Ver.2.1 to Ver.2.2, Build 6212, Tokyo, Japan) software system was used. This system consists of a camera (Olympus DP20) attached to a light microscope (Leica DM6200-Germany) and a computer with a software system. Hematoxylin & Eosine (H&E)-stained sections were put on the microscope tray, and their sectional boundaries were determined using this program. After determining the area, frames separated from each other were determined by pathologist random [22] (Figure 1).

Stereological analysis

The mean Caspase 3 positive cell numerical density was calculated using the fractional method, one of the stereological methods with an unbiased counting frame. Investigator (MicroBrightField Stereo Colchester, VT, CA) software system was used. This system consists of a camera attached to a light microscope, a motorized system that carries a microscope tray, and a computer with a software system. IHC-Caspase 3 stained sections were put on the microscope tray, and their sectional boundaries were determined using this program. After determining the area, frames separated from each other were determined by systematic random sampling of the sections, according to the rules of space fragmentation with the step interval of the x- and y-axis. Then, in 20 different selected areas, of all groups were measured following the method described by Mercantepe [22,23].

Statistical analysis

Data were statistically analyzed using SPSS Statistics 20.0 software (IBM Inc., Chicago, IL). Biochemical statistical analysis was performed as a mean ± standard deviation, and analyses were performed using differences between the groups were tested using one-way analysis of variance (ANOVA) followed by a Tukey HSD test, and a p value <.05 was selected as significant. Statistical analysis of the proximal and distal tubules area measurement area (µm²) and Caspase 3 positive cell numarical density were expressed as mean ± standard deviation, and analyses were performed using differences between the groups were tested using oneway analysis of variance (ANOVA) followed by a Duncan test, the numerical data of groups were analyzed (p value < .05 was selected as significant).

Table 2. Biochemical data.

	Kidney	
Group	TAS	TOS
Control	9.10 ± 0.28 ^{d,e,f}	$27.09 \pm 0.90^{c,d,e,f}$
Ethanol	$8.57 \pm 0.52^{c,d,e}$	$30.03 \pm 0.83^{a,c,d,e,f}$
Whortleberry 100 mg control	$9.82 \pm 0,57^{b,f}$	$23.27 \pm 0.70^{a,b,f}$
Cisplatin	$7.86 \pm 0.61^{a,c,d,e}$	$33.02 \pm 0.70^{a,b,c,d,e}$
Cisplatin + whortleberry 100 mg	$9.91 \pm 0.33^{a,b,f}$	$23.78 \pm 0.76^{a,b,f}$
${\sf Cisplatin+whortleberry\ 200mg}$	10.43 ± 0.41 ^{a,b,f}	$22.46 \pm 0.99^{a,b,f}$

Results

Biochemical results

There was no statistically difference between control, ethanol and whortleberry control groups (p > .05). Increased TOS levels and decreased TAS levels were only observed in cisplatin group (p < .05). Although a single dose of cisplatin decreased TAS and increased TOS levels, with the treatment of whortleberry extract and cisplatin combination increased TAS levels and decreased TOS levels (p < .05). There was no statistically significant difference between 100 mg and 200 mg whortleberry extract (p > .05) (Table 2).

Histopathological results

Light microscopy results

Renal tissues sections from control group showed reqular Bowman's capsules with normal renal tissue histological structural features (Figure 2(A)). Ethanol and whortleberry 100 mg groups had normal tubules and Bowman's capsules were regularly limited. Besides no pathology was monitored (Figure 2(B-D)). However, dilatation, vacuolization and loss of the tubular epithelial cells in the distal and proximal tubules, glomerular degeneration and edema were determined in kidney tissue from cisplatin group (Figure 2(E,F)). In addition, in the remaining tubular epithelium, the connection between the epithelial cell and basement membrane with dense chromatin containing atypical nuclei was lost. In the cisplatin + whortleberry 100 mg-treated group, the Bowman's capsules and proximal and distal tubules were regular, and no pathology was observed (Figure 2(G,H)). In addition, glomerular degeneration was decreased than cisplatin group. Otherwise, there was vascular congestion in the peritubular spaces (Figure 2(G,H)). Cisplatin + whortleberry 200 mg-treated group, in which the Bowman's capsules and proximal and distal tubules were regularly similar to the

cisplatin + whortleberry 100 mg-treated group (Figure 2(I,J)).

Immunohistochemical (IHC) results

The results also revealed larger Caspase-3 negative cell numerical density of the proximal and distal tubular epithelial cell of the cisplatin group compared to the control group (p < .05) (Figure 3(A,D)) (Table 5). Cisplatin + whortleberry 100 mg-treated group and cisplatin + whortleberry 200 mg-treated group showed less Caspase-3-negative cell numerical density than the cisplatin group (p < .05) (Figure 3(A, E–H)) (Table 5). Caspase-3-negative cell numerical density the same markers in cisplatin + whortleberry 100 mg-treated group sections was similar to those of the cisplatin + whortleberry 200 mg-treated group (p > .05) (Figure 3(E–H)) (Table 5). The results also revealed Caspase-3-negative cell numerical density of the epithelial cell area of the ethanol and whortleberry 100 mg groups similarly compared to the control group (p > .05) (Figure 3(B,E,F)) (Table 5).

Statistical results

The results also revealed larger proximal and distal tubules area measurement of the cisplatin group compared the control group (p < .05). Cisplatin + whortleberry 100 mg-treated and cisplatin + whortleberry 200 mg-treated group showed decreased proximal and distal tubules area than the cisplatin group (p < .05). Proximal and distal tubules area for the same markers in cisplatin + whortleberry 100 mg-treated group sections was similar to those of the cisplatin + whortleberry 200 mg treated-group. The results also revealed proximal and distal tubules area measurement of the epithelial cell area of the ethanol and whortleberry 100 mg groups similarly compared to the control group (p > .05) (Tables 3 and 4).

Discussion

Most of the scientific studies were investigated the effects of antioxidants on nephrotoxicity. On the other hand, our study is the first experimental showing to the antioxidant effect of the whortleberry on cisplatininduced nephrotoxicity in the literature. We used the cisplatin as an oxidant agent to obtain nephrotoxicity. In addition, whortleberry extract was performed as an antioxidant agent to reduce oxidative process. Although whortleberry extract combined with cisplatin, we observed that application of both 100 mg and 200 mg whortleberry extracts decreased the TOS levels

 $^{^{}a}p$ < .05 versus to control group. ^{b}p < .05 versus to ethanol group.

 $^{^{}c}p$ < .05 versus to whortleberry 100 mg control group.

 $^{^{}m d}p$ < .05 versus to cisplatin + whortleberry 100 mg group.

p < .05 versus to cisplatin + whortleberry 200 mg group.

p < .05 versus to cisplatin group.

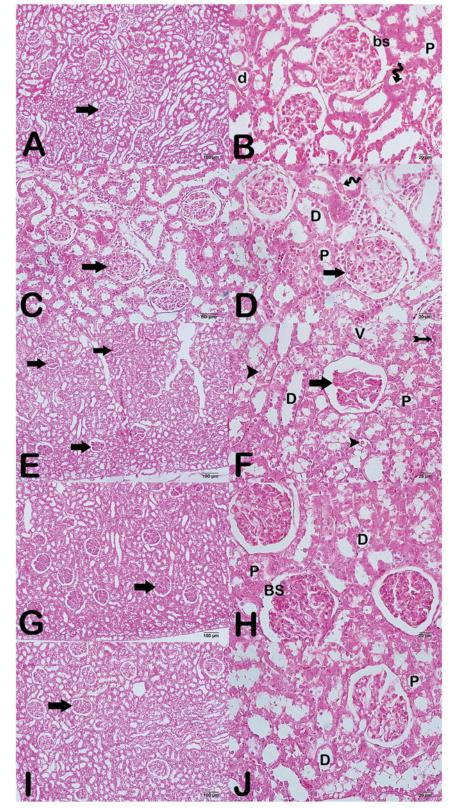

Figure 2. Light microscopic photographs from kidney tissue sections stained with H&E.

and increased TAS levels, as well. Any significant statistical difference was not observed between 100 mg and 200 mg whortleberry treatment. As a result of the biochemical procedure, we revealed the protective effect

of whortleberry extract against cisplatin-induced nephrotoxicity.

Although cisplatin is widely used a broad-spectrum chemotherapeutic agent in standard treatments of

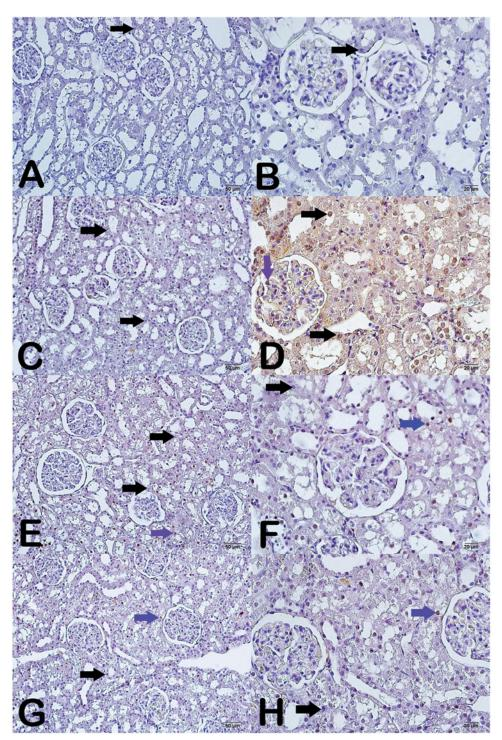

Figure 3. Light microscope image of testicular tissue by light microscopy. Caspase-3 staining.

many solid tumors, it has serious adverse effects on the various system [24]. Most common observed toxicities of cisplatin are nephrotoxicity, gastrotoxicity, myelosuppression, allergic reactions, hepatotoxicity, ototoxicity, and genotoxicity [5,25]. Miller et al. presented that while cisplatin is being used, various clinical disorders such as acute kidney injury, hypomagnesemia, Fanconisyndrome, distal renal tubular acidosis,

hypocalcemia, renal salt wasting, and hyperuricemia could be occurred [26]. Histopathological findings like interstitial congestion, an acute tubular injury which points out the nephrotoxicity was shown in an experimental study [27]. Yao reported in his review that from the beginning of the treatment just a few days later, approximately 33% of patients who performed highdose cisplatin have a severe renal injury [28].

Table 3. Proximal tubules area measurement (μm²) data.

Group	Proximal tubules area measurement (Mean ± Standard deviation)
Control	2646.42 ± 292.15 ^{a,c}
Ethanol	2618.13 ± 421.87 ^{c,d}
Whortleberry 100 mg	$3265.65 \pm 887.97^{a,c}$
Cisplatin	5839.64 ± 1269.50 ^b
Cisplatin + whortleberry 100 mg	$3541.78 \pm 2386.53^{a,c,d}$
Cisplatin + whortleberry 200 mg	2811.12 ± 483.26 ^{a,c,e}

 $^{^{}a}p > .05$ versus to control group.

Table 4. Distal tubules area measurement (μm²) data.

Group	Distal tubules area measurement (Mean ± Standard deviation)
Control	3602.18 ± 271.87 ^{a,c}
Ethanol	3890.18 ± 341.13 ^{c,d}
Whortleberry 100 mg	$3844.42 \pm 360.90^{a,c}$
Cisplatin	5619.00 ± 693.77 ^b
Cisplatin + whortleberry 100 mg	$3014.32 \pm 588.33^{a,c,d}$
Cisplatin + whortleberry 200 mg	3308.31 ± 582.82 ^{a,c,e}

 $_{\rm b}^{\rm a}p > .05$ versus to control group.

Table 5. Caspase-3 positive numerical density measurement (mm³) data.

Group	Caspase-3 positive numerical density (Mean ± Standard deviation)
Control	4.33 ± 1.03 ^{c,d}
Ethanol	$4.67 \pm 2.16^{a,c,d}$
Whortleberry 100 mg	$4.83 \pm 2.93^{a,c}$
Cisplatin	44.17 ± 17.53 ^b
Cisplatin + whortleberry 100 mg	$13.00 \pm 3.37^{a,c,d}$
Cisplatin + whortleberry 200 mg	11.25 ± 4.89 ^{a,c,e}

 $^{^{}a}p > .05$ versus to control group.

Cisplatin can guickly filter through the glomerular basal membrane due to low molecular weight and accumulates in the proximal tubular inner medulla and outer cortices. Because of the gradient difference, proximal tubules are more affected than distal and collecting tubules [29,30]. Oh and his friends presented that the tubular cell death was a main underlying histopathological feature of nephrotoxicity in their experimental study [24]. Various and complicated mechanisms including oxidative stress, DNA adducts, inflammation, mitochondrial dysfunction, apoptosis, and direct cytotoxicity are responsible for the nephrotoxicity of cisplatin [28,31]. Similar results were found histopathologically in our study. There was widespread loss of the tubular epithelial cells of the proximal and distal tubules in cisplatin group. In addition, glomerular degeneration increased, as well.

In the literature, it is controversial the effect of gender differences on cisplatin-induced nephrotoxicity. Although several studies showed protective effect of estradiol on cisplatin-induced nephrotoxicity [32,33], some studies reported no differences between gender [34,35]. In another study observed increased toxicity associated with high level of estradiol [32]. In present study, nephrotoxicity was observed in control group with cisplatin administration. Hence, we considered that in this experimental study estradiol did not protect kidney from cisplatin-induced nephrotoxicity.

Whortleberry which is a member of bilberry (V. myrtillus) family is a native fruit, growing in Rize where states North-east of Turkey. It could be widespread found in the herbaceous layer located plateaues around the mountainous terrain. It prevents various biomedical activities such as inflammatory process, age-related oxidative stress, various degenerative disorders [20]. This protective effect of whortleberry may occur via its high content of anthocyanin pigments. Anthocyanin is a soluble pigment which is consisted naturally and belongs to flavylium cation structure [13]. Thanks to anthocyanins, bilberries have commonly biological effects such as anti-inflammatory, anticarcinogenic, antioxidant, and remaining normal physiological functions [14,18]. Antioxidant effect of bilberry was obtained by Bao et al. in their mice model [13]. It was shown that bilberry could distribute in many organs such as liver, kidney, testes, and lung [36]. Ali et al. revealed that owing to its dual effect of both antioxidant activity and renal distribution, anthocyanin protects kidney against inflammation and fibrosis [37]. It is well known that the use of high dose cisplatin may be one of the pathways leading to nephrotoxicity by activating the Caspase pathway resulting in apoptosis [38,39]. In this present study, we revealed that performing both whortleberry extract 100 mg and 200 mg prevent the deterioration of the Bowman's capsules, proximal and distal's tubules epithelial cells from the toxic effects of cisplatin, in view of the histopathologically. But only increased Caspase-3 activity observed with cisplatin in proximal tubule, distal tubule and podocyte cells not also decreased Caspase-3 activity was observed in other groups. These results from our study support that the whortleberry has an antioxidant content.

Conclusions

In recent times, exposure to oxidative radicals is increasing steadily because of an increase in industrialization. Moreover, the use of oxidants in foods consumed daily or as drugs has prompted several researchers to identify substances with antioxidant properties. The results of

 $b^{'}p$ < .05 versus to control group.

 $^{^{}c}p$ < .05 versus to cisplatin group.

p > .05 versus to cisplatin + whortleberry 200 mg group.

 $^{^{\}rm e}p > .05$ versus to cisplatin + whortleberry 100 mg group.

p < .05 versus to control group.

 $^{^{}c}p$ < .05 versus to cisplatin group. ^{d}p > .05 versus to cisplatin + whortleberry 200 mg group.

 $^{^{\}rm e}p > .05$ versus to cisplatin + whortleberry 100 mg group.

 $^{^{}b}n < .05$ versus to control group.

 $^{^{}c}p$ < .05 versus to cisplatin group. ^{d}p > .05 versus to cisplatin + whortleberry 200 mg group.

 $^{^{}e}p > .05$ versus to cisplatin + whortleberry 100 mg group.



the present study showed the antioxidant effects of whortleberries, which are grown abundantly, can be obtained easily and are inexpensive, against cisplatininduced nephrotoxicity. Therefore, we believe that whortleberries should be included in the daily diet of patients showing oxidative stress to induce antioxidant effects. Moreover, additional large-scale, population-based randomized controlled trials should be performed to determine the antioxidant effects of whortleberries in humans.

Disclosure statement

No potential conflict of interest was reported by the authors.

Funding

This study was funded by Recep Tayyip Erdogan University (Award ID: TSA-2016-547).

ORCID

Huseyin Eren (D) http://orcid.org/0000-0002-1406-8781 Hasan Riza Aydin (b) http://orcid.org/0000-0002-6272-6929

References

- Kim SH, Hong KO, Hwang JK, et al. Xanthorrhizol has a potential to attenuate the high dose cisplatininduced nephrotoxicity in mice. Food Chem Toxicol. 2005;43:117-122.
- [2] Bolaman Z, Köseoğlu MH, Demir S, et al. Effect of α -tocopherol on lipid peroxidation caused by cisplatin in rat kidney. Turk J Haematol. 2003:20:35-38.
- Karimi G, Ramezani M, Tahoonian Z. Cisplatin nephro-[3] toxicity and protection by milk thistle extract in rats. Evid Based Complement Alternat Med. 2005;2: 383-386.
- [4] Yilmaz HR, Iraz M, Sogut S, et al. The effects of erdosteine on the activities of some metabolic enzymes during cisplatin-induced nephrotoxicity in rats. Pharmacol Res. 2004;50:287-290.
- Nazıroǧlu M, Karaoğlu A, Aksoy AO. Selenium and high dose vitamin E administration protects cisplatininduced oxidative damage to renal, liver and lens tissues in rats. Toxicology. 2004;195:221-230.
- Dillioglugil M, Maral Kir H, Gulkac M, et al. Protective effects of increasing vitamin E and a doses on cisplatin-induced oxidative damage to kidney tissue in rats. Urol Int. 2005;75:340-344.
- Mayne ST. Antioxidant nutrients and chronic disease: use of biomarkers of exposure and oxidative stress status in epidemiologic research. J Nutr. 2003;133: 933S-940S.
- [8] Kerr ME, Bender CM, Monti EJ. An introduction to oxygen free radicals. Heart Lung. 1996;25:200-209.

- Carvalho LF, Silva AMF, Carvalho AA. The use of antioxidant agents for chemotherapy-induced peripheral neuropathy treatment in animal models. Clin Exp Pharmacol Physiol. 2017;44(10):971-979.
- Sahu D, Sharma S, Singla RK, et al. Antioxidant activity and protective effect of suramin against oxidative stress in collagen induced arthritis. Eur J Pharm Sci. 2017;101:125-139.
- Halliwell B, Murcia MA, Chirico S, et al. Free radicals and [11] antioxidants in food and in vivo: what they do and how they work. Crit Rev Food Sci Nutr. 1995;35:7-20.
- Yao N, Lan F, He R-R, et al. Protective effects of bil-[12] berry (Vaccinium myrtillus L.) extract against endotoxin-induced uveitis in mice. J Agric Food Chem. 2010;58:4731-4736.
- Bao L. Yao X-S. Tsi D. et al. Protective effects of bil-[13] berry (Vaccinium myrtillus L.) extract on KBrO3-induced kidney damage in mice. J Agric Food Chem. 2008;56:420-425.
- [14] Wada L, Ou B. Antioxidant activity and phenolic content of Oregon caneberries. J Agric Food Chem. 2002;50:3495-3500.
- Moyer RA, Hummer KE, Finn CE, et al. Anthocyanins, [15] phenolics, and antioxidant capacity in diverse small fruits: vaccinium, rubus, and ribes. J Agric Food Chem. 2002;50:519-525.
- Sellappan S, Akoh CC, Krewer G. Phenolic compounds [16] and antioxidant capacity of Georgia-grown blueberries Agric Chem. and blackberries. J Food 2002;50:2432-2438.
- Wang J, Mazza G. Inhibitory effects of anthocyanins and other phenolic compounds on nitric oxide production in LPS/IFN-gamma-activated RAW 264.7 macrophages. J Agric Food Chem. 2002;50:850-857.
- [18] Veljković M, Pavlović DR, Stojiljković N, et al. Bilberry: chemical profiling, in vitro and in vivo antioxidant activity and nephroprotective effect against gentamicin toxicity in rats. Phytother Res. 2017;31:115-123.
- [19] Bolaman Z, Köseoğlu MH, Demir S, et al. Effect of $\alpha\text{-tocopherol}$ on lipid peroxidation caused by cisplatin in rat kidney. Kidney. 2003;20(1):35-38.
- [20] Bao L, Yao X-S, Yau C-C, et al. Protective effects of bilberry (Vaccinium myrtillus L.) extract on restraint stress-induced liver damage in mice. J Agric Food Chem. 2008;56:7803-7807.
- [21] Yilmaz A, Tumkaya L, Akyildiz K, et al. Lasting hepatotoxic effects of prenatal mobile phone exposure. J Matern Fetal Neonatal Med. 2017;30:1355-1359.
- [22] Akca G, Eren H, Tumkaya L, et al. The protective effect of astaxanthin against cisplatin-induced nephrotoxicity in rats. Biomed Pharmacother. 2018;100:575-582.
- [23] Mercantepe T, Unal D, Selli J, et al. Protective effects of estrogen and bortezomib in kidney tissue of postmenopausal rats: an ultrastructural study. Renal Failure. 2016;38:1129-1135.
- [24] Oh G-S, Kim H-J, Shen A, et al. Cisplatin-induced kidney dysfunction and perspectives on improving treatment strategies. Electrolyte Blood Press. 2014;12: 55-65.
- [25] Sastry J, Kellie SJ. Severe neurotoxicity, ototoxicity and nephrotoxicity following high-dose cisplatin and amifostine. Pediatr Hematol Oncol. 2005;22:441-445.

- [26] Miller RP, Tadagavadi RK, Ramesh G, et al. Mechanisms of cisplatin nephrotoxicity. Toxins (Basel). 2010;2:2490–2518.
- [27] Alhoshani AR, Hafez MM, Husain S, et al. Protective effect of rutin supplementation against cisplatin-induced Nephrotoxicity in rats. BMC Nephrol. 2017;18:194.
- [28] Yao X, Panichpisal K, Kurtzman N, et al. Cisplatin nephrotoxicity: a review. Am J Med Sci. 2007;334:115–124.
- [29] Kuhlmann M, Burkhardt G, Köhler H. Insights into potential cellular mechanisms of cisplatin nephrotoxicity and their clinical application. Nephrol Dial Transplant. 1997;12:2478–2480.
- [30] Pabla N, Dong Z. Cisplatin nephrotoxicity: mechanisms and renoprotective strategies. Kidney Int. 2008;73:994–1007.
- [31] Jiang M, Dong Z. Regulation and pathological role of p53 in cisplatin nephrotoxicity. J Pharmacol Exp Ther. 2008;327:300–307.
- [32] Nematbakhsh M, Pezeshki Z, Jazi FE, et al. Cisplatininduced nephrotoxicity; protective supplements and gender differences. Asian Pac J Cancer Prev. 2017;18:295.
- [33] Nematbakhsh M, Ebrahimian S, Tooyserkani M, et al. Gender difference in cisplatin-induced nephrotoxicity

- in a rat model: greater intensity of damage in male than female. Nephrourol Mon. 2013;5:818.
- [34] Ghasemi M, Nematbakhsh M, Pezeshki Z, et al. Nephroprotective effect of estrogen and progesterone combination on cisplatin-induced nephrotoxicity in ovariectomized female rats. Indian J Nephrol. 2016;26:167.
- [35] Lu Y, Kawashima A, Horii I, et al. Cisplatin-induced cytotoxicity in BSO-exposed renal proximal tubular epithelial cells: sex, age, and species. Renal Failure. 2005;27:629–633.
- [36] Sakakibara H, Ogawa T, Koyanagi A, et al. Distribution and excretion of bilberry anthocyanins [corrected] in mice. J Agric Food Chem. 2009;57:7681–7686.
- [37] Ali BH, Cahliková L, Opletal L, et al. Effect of aqueous extract and anthocyanins of calyces of *Hibiscus sabdariffa* (Malvaceae) in rats with adenine-induced chronic kidney disease. J Pharm Pharmacol. 2017;69(9):1219–1229.
- [38] Ramesh G, Reeves WB. Salicylate reduces cisplatin nephrotoxicity by inhibition of tumor necrosis factor- α . Kidney Int. 2004;65:490–498.
- [39] Strasser A, O'Connor L, Dixit VM. Apoptosis signaling. Annu Rev Biochem. 2000;69:217–245.