

Journal of Experimental and Clinical Medicine https://dergipark.org.tr/omujecm



Research Article

J Exp Clin Med 2022; 39(2): 492-496 **doi:** 10.52142/omujecm.39.2.36

Comparison of endoloop and Hem-o-lok clip for stump closure in laparoscopic appendectomy: which one is more cost-effective. A retrospective study

Mikail UYAN^{1,*}^(b), Türker ACEHAN²^(b), Ahmet KARAKAYA¹^(b), Süleyman KALCAN¹^(b), Ali ÖZDEMİR¹^(b), Kadir TOMAS¹^(b)

¹Department of General Surgery, Faculty of Medicine, Recep Tayyip Erdoğan University Rize, Turkey ²Department of Surgical Oncology, Faculty of Medicine, Recep Tayyip Erdoğan University Rize, Turkey

Received: 14.07.2021 •	Accepted/Published Online: 05.03.2022	•	Final Version: 18.03.2022
-------------------------------	---------------------------------------	---	---------------------------

Abstract

We aimed to show the effect of closure of the appendix stump with different methods during laparoscopic appendectomy (LA), on postoperative complications, healing process and costs. Patients who underwent LA due to acute appendicitis in the last 5 years in Rize were retrospectively analyzed. Our study includes comparative analysis on two patient groups in which we carried LA. We used endoloop (EL) in Group 1 and hemo-lok polymeric clip (HC) in Group 2 to close the appendix stump. Patients were compared in terms of demographic characteristics, American Society of Anesthesiologists (ASA) score, preoperative white blood cell and C-reactive protein (CRP) elevation, whether a drain was used, appendix diameter, pathological diagnosis, postoperative complications, duration of surgery and length of stay, and cost. Of 209 patients, 111 (51.2%) were male and 98 (48.8%) were female. The frequency of drain placement was higher in Group 2 (P = 0.005). No stump leakage was observed in either group, but the incidence of other postoperative complications was significantly higher in the EL group (P=0.041). The use of HC is cheaper than the use of EL. There was no significant difference in other parameters. Both EL and HC are used safely in LA. Although both methods do not have obvious advantages over each other, HC stands out one step further due to its more affordable cost and less possibility of postoperative complications.

Keywords: appendectomy, complications, stump, laparoscopy

1. Introduction

Acute appendicitis (AA) is the most common cause of emergency surgery worldwide. The standard technique is open appendectomy using the Mc-Burney incision. Laparoscopic appendectomy (LA) was first performed in 1983 as an alternative to open appendectomy (1). With advances in laparoscopy and surgical instruments, the laparoscopic approach to appendectomy has gained wide acceptance over the years.

LA is a safe procedure that provides shorter hospital stay, less wound infection, and faster postoperative recovery (2). LA is recommended as the first choice, especially in the elderly, obese patients and women (3, 4). The most important step in avoiding complications such as appendiceal stump leakage, peritonitis, sepsis, and fistula that may develop in the postoperative period during appendectomy is the safe closure of the stump (5). Many different methods have been used to close the stump in LA. Endoloop, non-absorbable polymeric clips, titanium clips, extracorporeal knots, intracorporeal ligatures, staples and ligasure are among these stump closure methods (3). There is no consensus on which of these methods is the gold Standard (6). The ideal method for appendiceal stump closure should be safe, accessible, simple to use, and cost-effective (7-10). Stapler use is the safest and most expensive closure method, especially in inflamed, enlarged and wide-based stumps (7). The use of the Endoloop (EL) is technically complex and may require short training, but it is less costly than staples (11). Hem-o-lok polymeric clip (HC), stands out in terms of ease of use, reduction in operation time and cost (12).

2. Materials and Methods

Our study was carried out retrospectively with the approval of the ethics committee of Recep Tayyip Erdogan University, Faculty of Medicine (approval date:25/11/2021, number: 2021/205). Two hundred and nine patients who underwent LA between January 2018 and September 2021 at Rize Recep Tayyip Erdoğan University Training and Research Hospital were included in the study. The appendix stump was closed with EL (CovidienTM, SurgitieTM, Ligating Loop with Delivery System, United States) or HC (Hem-o-lok ligation system, Teleflex Medical, North Carolina, United States). Patients whose appendix stump was closed using a single EL were included in Group 1, and patients whose appendiceal stump was closed using a single HC were included in Group 2.

Patients who used different stump closure techniques, had two or more ligatures, and were converted to open appendectomy for any reason were not included in the study. Patients' age, gender, American Society of Anesthesiologists (ASA) score, preoperative white blood cell and C-reactive protein (CRP) elevation, whether a drain was used, appendix diameter, pathological diagnosis, postoperative complications, duration of surgery and hospitalization, cost were recorded separately for Group 1 and Group 2. Differences between groups were compared.

2.1 Surgical technique

All operations were performed by the same surgical team and a standard protocol was followed in the surgical procedure.In general anesthesia induction, two grams of intravenous cefazolin was administered as antibiotic prophylaxis.A 10 mm trocar was placed above the umbilicus, followed by a 30° scope and examination of the peritoneal cavity. A 5 mm trocar was placed 4-5 cm above the pubis in the midline, and the second trocar (5 mm in Group 1, 10 mm in Group 2) was placed in the left lower quadrant. (Fig. 1).

The mesoappendix was resected with a 5 mm vessel closure device ligasure (CovidienTM LigaSureTM Maryland Jaw Laparoscopic Sealer/Divider, Unites States). In Group 1, a single EL was placed on the base of the appendix, and in Group 2, a single HC was placed on the base of the appendix and cut using a ligasure (Fig. 2). Different methods were used when the stump of the appendix could not be closed safely using a single EL or a single HC. Laparoscopic stapler, double EL or double HC were used in these cases, but these cases were excluded from the study. The use of a drain was not standard, this was decided during the procedure. A sampling bag was used for perforated appendicitis.

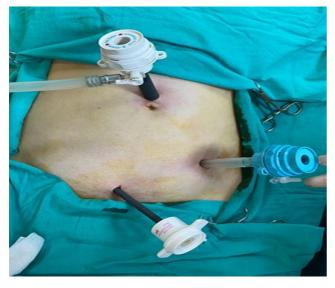

Fig. 1. Locations of the trocars

2.2 Statistical analysis

Statistical analyzes were performed with IBM SPSS V22

(Chicago, Unites States). Categorical data were presented with numbers and percentages, and continuous variables with mean and standard deviation. The distribution properties of continuous variables were evaluated with the Kolmogorov-Smirnov test and the Shapiro-Wilk test. Chi-square test was used to evaluate the relationship between stump closure technique and categorical variables, and Mann Whitney-U test was used to evaluate its relationship with continuous variables. The statistical significance level was accepted as P <0.05 in all statistical analyses.

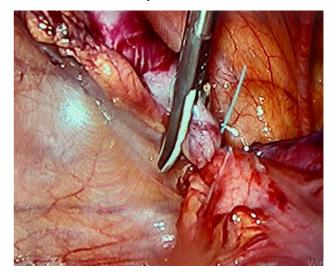

Fig. 2. Closing of the appendicular stump with application of $\$ one endoloop and cut off with ligasure

3. Results

There were 107 (51.2%) patients in Group 1 and 102 (48.8%) patients in Group 2. Of 209 patients, 111 (53.1%) were male and 98 (46.9%) were female. The mean age was 39.8 (minimum 18, maximum 90 years). Demographic data of the patients are defined in Table 1. There was no difference in terms of comorbid diseases in both groups according to ASA scores (P =0.659, Table 1). There was no difference between the groups in terms of preoperative white blood cell and CRP elevation (P =0.842, P =0.498, respectively Table 1). Mean operative times were 54 and 55 minutes for Group 1 and Group 2, respectively (P =0.321, Table 2).

The use of drains was significantly higher in Group 2 (P =0.005, Table 2). On macroscopic examination, appendix diameter was similar between both groups (P =0.865, Table 2). There was no difference between the two groups in terms of pathological diagnosis (P =0.830, Table 2). No stump leakage was observed in any patient in either group. Other postoperative complications were significantly higher in Group 1 (P =0.041, Table 2). Mean length of hospital stay was similar in both groups (P =0.436, Table 2). While the cost of one EL used in Group 1 is approximately \$43, the cost of one HC used in Group 2 is approximately \$6. The cost of EL associated with cost effectiveness is approximately 7 times higher (Table 2).

Table 1.Demographic characteristics of patients and preoperative findings

	Group 1 (Endoloop) n:107	Group 2 (Hem-o-lok) n:102	Р
Gender,n(%)			
Male	57(53.3)	54(52.9)	0.962
Female	50(46.7)	48(47.1)	0.450
Age,years (min-max),(SD)	40.4 (18-81) (±15.94)	39.2	0.450
A1	30	34	0.659
A2	62	53	
A3	15	15	
WBC height,n(%)			
Yes	81(75.7)	76(14.5)	
No	26(24.3)	26(25.5)	0.842
CRP Height,n(%)			
Yes	79(73.8)	71(69.6)	
No	28(26.2)	31.(30.3)	0,498

min = minimum, max = maximum; SD = standard deviation; ASA= American society of anesthesiologists; WBC = white blood cell; CRP= C-reactive protein.

Table 2. Peroperative and postoperative findings

able 2.1 croperative and postoperative fine	lings		
	Group 1 (Endoloop) n:107	Group 2 (Hem-o-lok) n:102	Р
Operation time, minutes	54.1	55.5	0.321
(min-max),(SD)	(25-120)(±25.3)	(20-120)(±22.6)	
Drain use,n(%)			
Yes	23(21.5)	40(39.2)	0.005
No	84(78.5)	62(60.8)	
Appendix diameter,mm	11.07	11.58	0.865
(min-max), (SD)	(4-28)(±4.65)	(5-40)(±5.98)	
Pathology,n(%)			
Kataral	79(73.8)	69(67.6)	
Perforated	6(5.6)	5(4.9)	0.830
Gangrenous/phlegmon	14(13.1)	18(17.6)	
Lymphoid hyperplasia	5(4.7)	7(6.9)	
Incidental tumor	3(2.8)	3(2.9)	
Postoperative complication,n(%)			
Yes	17(15.9)	7(6.9)	0.041
No	90(84.1)	95(93.1)	
Postoperative complications,n(%)			
Wound infection	3(2.8)	1(0.9)	
Intra-abdominal abscess	3(2.8)	2(1.9)	
Hematoma/bleeding	3(2.8)	1(0.9)	
Brid	4(3.7)	4(3.9)	
Other (pulmonary, cardiac etc.)	5(4.7)	3(2.9)	
Length of stay, days	2.82	2.29	0.436
(min-max), (SD)	(1-13)(±2.69)	(1-13)(±1.86)	
Cost,Turkish Liras(\$)	395(43)	58(6)	

min = minimum; max = maximum; SD = standard deviation.

4. Discussion

Today, with the widespread use of laparoscopy in every field and the development of technological surgical instruments, LA has become a preferred method by many surgeons in the treatment of acute appendicitis.LA has advantages such as shorter hospital stay, less wound infection, shorter return to daily life, less postoperative ileus, less postoperative pain, and better cosmetic results (13,14). In addition, it is one of the advantages of the laparoscopic approach to distinguish other gastrointestinal pathologies or gynecological pathologies that can mimic appendicitis clinically, and to evaluate the abdomen completely (15,16). The most important step to avoid serious complications such as stump leakage, peritonitis, and sepsis after appendectomy is the safe closure of the appendix stump. Stump leakage may occur when unsafe techniques are used (17,18). No technique has yet been shown to be superior to the other in closure of the appendix stump (19). The ideal method should be safe, accessible, simple to use, cost-effective, and have acceptable complication rates.Intracorporeal or extracorporeal simple ligation, EL, metal or polymeric clips, and endostaps have been described for safe stump closure in LA (20). Bali et al. compared EL and intracorporeal knotting in their study, and they found no difference between the groups, except that the operation time was shorter in patients using EL (21). In a study comparing HC and metal clips, metal clips were found to be more cost-effective (22). Arer et al. reported in their study that extracorporeal knotting is an effective, safe and cost-effective alternative to HCs (23). There are multiple studies comparing HC and EL. In all of these studies, it was reported that HC can be applied more easily, in a short time, and is cheaper (24,25). In our study, no significant difference was observed in terms of operation times in both groups. This does not mean that HC is not feasible in a shorter time.In our study, more drains were used in the HC group. Patients in the HC group were more complicated cases, and therefore, the operation time may have been prolonged, making them similar to the EL group (Table 2). Knight et al. He evaluated 10 studies involving 7 prospective and 1 randomized controlled 702 patients on appendiceal stump closure methods between 2000 and 2017 (26). As a result of this study, it was determined that the HC method had the lowest complication rate compared to other techniques.In our study, various complications were experienced in 26 patients, and postoperative complications were significantly less common in the HC group, consistent with the literature (Table 2). HCs are used safely in cystic duct ligation, ureter ligation and vessel ligation (27). HC may have caused fewer complications due to its robust structure and secure locking mechanism. It has been reported that the safest method is endoscopic stapler in cases where the appendix stump cannot be closed safely with other techniques (28). However, this method has disadvantages such as long working time, high cost and trocar site hernia.In our study, a 10 mm trocar was used in the left lower quadrant of the HC group, and the risk for trocar site hernia may have increased, but we could not have detected it correctly due to the short postoperative follow-up period.In terms of cost, the use of HC in our study is approximately 7 times cheaper than the use of EL and is compatible with the literature.

This study has several limitations. Our study is a retrospective study and it is impossible to randomize patients. Most of the patients who underwent LA are discharged within a day or two. Complications following supportive treatment may not have been detected in some of the patients included in the study due to the short follow-up period.

Both EL and HC are suitable surgical options for safe closure of the appendix stump in LA. HC appears to be slightly superior to EL due to its ease of administration, fewer postoperative complications, and lower costs.

Conflict of interest

The authors declared no conflict of interest.

Funding

No funding was used for the study.

Acknowledgments

This research was performed in accordance with, Departments of General Surgery, Recep Tayyip Erdoğan University Medical Faculty, Rize, Turkey

References

- Semm K. Endoscopic appendectomy. Endoscopy. 1983 Mar;15(2):59-64. doi: 10.1055/s-2007-1021466. PMID: 6221925.
- 2. Guller U, Hervey S, Purves H, Muhlbaier LH, Peterson ED,

Eubanks S, Pietrobon R. Laparoscopic versus open appendectomy: outcomes comparison based on a large administrative database. Ann Surg. 2004 Jan;239(1):43-52. doi: 10.1097/01.sla.0000103071.35986.c1. PMID: 14685099; PMCID: PMC1356191.

- Mayir B, Bilecik T, Ensari CO, Oruc MT. Laparoscopic appendectomy with hand-made loop. Wideochir Inne Tech Maloinwazyjne. 2014 Jun;9(2):152-6. doi: 10.5114/wiitm.2014.41624. Epub 2014 Mar 24. PMID: 25097680; PMCID: PMC4105669.
- Agresta F, Arezzo A, Allaix ME, Arolfo S, Anania G. Current status of laparoscopic colorectal surgery in the emergency setting. Updates Surg. 2016 Mar;68(1):47-52. doi: 10.1007/s13304-016-0356-1. Epub 2016 Mar 25. PMID: 27040274.
- Soll C, Wyss P, Gelpke H, Raptis DA, Breitenstein S. Appendiceal stump closure using polymeric clips reduces intraabdominal abscesses. Langenbecks Arch Surg. 2016 Aug;401(5):661-6. doi: 10.1007/s00423-016-1459-3. Epub 2016 Jun 13. PMID: 27294658.
- Lasek A, Wysocki M, Mavrikis J, Myśliwiec P, Bobowicz M, Dowgiałło-Wnukiewicz N, Kenig J, Stefura T, Walędziak M, Pędziwiatr M; Pol-LA (Polish Laparoscopic Appendectomy) Collaborative Study Group. Comparison of stump closure techniques during laparoscopic appendectomies for complicated appendicitis - results from Pol-LA (Polish laparoscopic appendectomy) multicenter large cohort study. Acta Chir Belg. 2020 Apr;120(2):116-123. doi: 10.1080/00015458.2019.1573527. Epub 2019 Feb 12. PMID: 30747049.
- Partecke LI, Kessler W, Patrzyk M, Heidecke CD, Bernstorff WV. Comparison Among Different Closure Methods of the Appendicular Stump in Laparoscopic Appendectomy. Surg Technol Int. 2011 Dec;21:85-91. PMID: 22504974.
- Beldi G, Muggli K, Helbling C, Schlumpf R. Laparoscopic appendectomy using endoloops: a prospective, randomized clinical trial. Surg Endosc. 2004 May;18(5):749-50. doi: 10.1007/s00464-003-9156-z. Epub 2004 Mar 19. PMID: 15026904.
- **9.** Delibegović S, Matović E. Hem-o-lok plastic clips in securing of the base of the appendix during laparoscopic appendectomy. Surg Endosc. 2009 Dec;23(12):2851-4. doi: 10.1007/s00464-009-0493-4. Epub 2009 May 14. PMID: 19440790.
- 10. Gomes CA, Sartelli M, Di Saverio S, Ansaloni L, Catena F, Coccolini F, Inaba K, Demetriades D, Gomes FC, Gomes CC. Acute appendicitis: proposal of a new comprehensive grading system based on clinical, imaging and laparoscopic findings. World J Emerg Surg. 2015 Dec 3;10:60. doi: 10.1186/s13017-015-0053-2. PMID: 26640515; PMCID: PMC4669630.
- **11.** Miyano G, Urao M, Lane GJ, Kato Y, Okazaki T, Yamataka A. A prospective analysis of endoloops and endostaples for closing the stump of the appendix in children. J Laparoendosc Adv Surg Tech A. 2011 Mar;21(2):177-9. doi: 10.1089/lap.2010.0140. Epub 2011 Jan 8. PMID: 21214418.
- 12. Colak E, Kement M, Ozlem N, Mutlu T, Yildirim K, Gurer A, Aktimur R. A comparison of nonabsorbable polymeric clips and endoloop ligatures for the closure of the appendicular stump in laparoscopic appendectomy: a prospective, randomized study. Surg Laparosc Endosc Percutan Tech. 2013 Jun;23(3):255-8. doi: 10.1097/SLE.0b013e31828b8382. PMID: 23751988.
- 13. Ortega AE, Hunter JG, Peters JH, Swanstrom LL, Schirmer B. A prospective, randomized comparison of laparoscopic appendectomy with open appendectomy. Laparoscopic Appendectomy Study Group. Am J Surg. 1995 Feb;169(2):208-

12; discussion 212-3. doi: 10.1016/s0002-9610(99)80138-x. PMID: 7840381.

- 14. Wei B, Qi CL, Chen TF, Zheng ZH, Huang JL, Hu BG, Wei HB. Laparoscopic versus open appendectomy for acute appendicitis: a metaanalysis. Surg Endosc. 2011 Apr;25(4):1199-208. doi: 10.1007/s00464-010-1344-z. Epub 2010 Sep 17. PMID: 20848140.
- Loh A, Taylor RS. Laparoscopic appendicectomy. Br J Surg. 1992 Apr;79(4):289-90. doi: 10.1002/bjs.1800790402. PMID: 1533558.
- Schreiber JH. Early experience with laparoscopic appendectomy in women. Surg Endosc. 1987;1(4):211-6. doi: 10.1007/BF00591150. PMID: 2970683.
- Delibegović S, Karabeg R, Simatović M. Securing the base of the appendix during laparoscopic appendectomy. Med Glas (Zenica).
 2020 Aug 1;17(2):252-255. doi: 10.17392/1131-20. PMID: 32253902.
- Makaram N, Knight SR, Ibrahim A, Patil P, Wilson MSJ. Closure of the appendiceal stump in laparoscopic appendectomy: A systematic review of the literature. Ann Med Surg (Lond). 2020 Aug 4;57:228-235. doi: 10.1016/j.amsu.2020.07.058. PMID: 32802324; PMCID: PMC7419254.
- Mannu GS, Sudul MK, Bettencourt-Silva JH, Cumber E, Li F, Clark AB, Loke YK. Closure methods of the appendix stump for complications during laparoscopic appendectomy. Cochrane Database Syst Rev. 2017 Nov 13;11(11):CD006437. doi: 10.1002/14651858.CD006437.pub3. PMID: 29190038; PMCID: PMC6486128.
- 20. Gomes CA, Junior CS, de Peixoto RO, Netto JM, Gomes CC, Gomes FC. Appendiceal stump closure by metal endoclip in the management of complicated acute appendicitis. World J Emerg Surg. 2013 Sep 18;8(1):35. doi: 10.1186/1749-7922-8-35. PMID: 24047531; PMCID: PMC3874646
- 21. Bali İ, Karateke F, Özyazıcı S, Kuvvetli A, Oruç C, Menekşe E, Emir S, Özdoğan M. Comparison of intracorporeal knotting and endoloop for stump closure in laparoscopic appendectomy. Ulus Travma Acil Cerrahi Derg. 2015 Dec;21(6):446-9. doi:

10.5505/tjtes.2015.56798. PMID: 27054634.

- 22. Rickert A, Bönninghoff R, Post S, Walz M, Runkel N, Kienle P. Appendix stump closure with titanium clips in laparoscopic appendectomy. Langenbecks Arch Surg. 2012 Feb;397(2):327-31. doi: 10.1007/s00423-011-0869-5. Epub 2011 Nov 12. PMID: 22081240; PMCID: PMC3261406.
- Arer IM, Avci T, Yabanoglu H. Hand-made Extracorporeal Knotting versus Hem-o-Lok Clip for Stump Closure in Laparoscopic Appendectomy. J Coll Physicians Surg Pak. 2019 Dec;29(12):1203-1206. doi: 10.29271/jcpsp.2019.12.1203. PMID: 31839096.
- 24. Akbiyik F, Senel E, Bayram-Kabacam G, Demirkan H, Atayurt H, Tiryaki T. A comparison of polymer clips and endoloop applications for securing the appendiceal stump during laparoscopic surgery in children. Surg Laparosc Endosc Percutan Tech. 2011 Oct;21(5):349-52. doi: 10.1097/SLE.0b013e31822d68ca. PMID: 22002272.
- 25. Lucchi A, Berti P, Grassia M, Siani LM, Gabbianelli C, Garulli G. Laparoscopic appendectomy: Hem-o-lok versus Endoloop in stump closure. Updates Surg. 2017 Mar;69(1):61-65. doi: 10.1007/s13304-016-0413-9. Epub 2016 Dec 24. PMID: 28013455.
- **26.** Knight SR, Ibrahim A, Makaram N, Patil P, Wilson MSJ. The use of polymeric clips in securing the appendiceal stump during laparoscopic appendicectomy: a systematic review. Eur J Trauma Emerg Surg. 2019 Aug;45(4):665-670. doi: 10.1007/s00068-019-01105-5. Epub 2019 Feb 28. PMID: 30815719.
- 27. Schick KS, Hüttl TP, Fertmann JM, Hornung HM, Jauch KW, Hoffmann JN. A critical analysis of laparoscopic appendectomy: how experience with 1,400 appendectomies allowed innovative treatment to become standard in a university hospital. World J Surg. 2008 Jul;32(7):1406-13. doi: 10.1007/s00268-007-9429-0. PMID: 18224478.
- Matyja M, Strzałka M, Rembiasz K. Laparosocopic Appendectomy, Cost-Effectiveness of Three Different Techniques Used to Close the Appendix Stump. Pol Przegl Chir. 2015 Dec;87(12):634-7. doi: 10.1515/pjs-2016-0015. PMID: 26963058.